http://jmscr.igmpublication.org/home/ ISSN (e)-2347-176x ISSN (p) 2455-0450 crossref DOI: https://dx.doi.org/10.18535/jmscr/v8i1.22



Journal Of Medical Science And Clinical Research

Original Article Histopathological evaluation of bone lesions in tertiary care centre

Authors

Dr M A Sameer, Dr Rupali G Sonwane*

Dr Shankarrao Chavan Government Medical College Vishnupuri, Nanded *Corresponding Author Dr Rupali G Sonwane

Abstract

Objectives: To study the histopathological features of bone lesion and correlate them with age, site and type of lesions.

Material and Methods: *This study was undertaken in department of pathology, Dr SCGMC, Nanded for period of 3 years from November 2016-November 2019to determine the histopathological findings in bone lesions.*

Results: Total 60 cases were studied out which nonneoplastic lesions comprised 32 cases (53.33%), 21 cases (35%) had benign tumors and malignant tumors accounted for 7 cases (11.66%). Bone lesions were more common in < 20 years age group (31.66%). Male to female ratio in bone lesions is 1.5:1. The most common site of bone lesion is femur (20/60), followed by tibia (15/60), humerus (11/60), radius (7/60), ulna (4/60), small bones (3/60).

Conclusion: The most common lesions are non neoplastic followed by benign neoplastic tumors then malignant neoplastic tumors. All are more common in younger age group with male predominance. The most common site involved is femur.

Keywords: Non neoplastic, neoplastic, bone lesions.

Introduction

Bone is made of cartilage, osteoid, fibrous tissue, and bone marrow elements, with each tissue having a potential to develop a lesion either benign or malignant¹. The gamut of bone lesions ranges from inflammation, degenerative changes, and metabolic diseases to neoplasm^{2,3}. A spectrum of pathological bone lesions can be presented in any form from inflammatory to neoplastic conditions. It is important to remember, that some benign processes such as osteomyelitis can mimic malignant tumours, and some malignant lesions like metastases or myeloma, can mimic benign. It is difficult to determine radiologically with plain film imaging whether a bone lesion is benign or malignant⁴.Bone tumours and tumour-like lesions occur mainly between the first and fourth decades of life. It is therefore clear that these tumours have a potentially devastating effect on the most productive segment of the population⁵. Neoplasms and tumour like conditions of bone are rare. Thus, orthopaedic surgeons, radiologists, and pathologists generally have little experience with these lesions. Bone lesions often pose diagnostic challenges to surgical pathologists. Therefore, an integrated approach involving radiographic,

histologic, and clinical data are necessary to form an accurate diagnosis and to determine the degree of activity and malignancy of each lesion⁶. Definitive clinical diagnosis of bone lesion is often difficult, so it is essential to identify the lesion correctly before deciding the line of treatment, be it simple currettement, excision surgery, amputation or irradiation⁷.

Aims and Objective

To study the histopathological features of bone lesion and correlate them with age, site and type of lesions.

Material and Methods

This study conducted in the Department of Pathology at SCGMC, Vishnupuri, Nanded over a period of 3 years from November 2016-November 2019. All the histopathological reports and slides of patients who had bone tissue biopsies were reviewed to provide relevant information on age, sex, histopathological interpretation, and the anatomical site of occurrence. All tumours of hematopoietic and odontogenic origin were excluded in this study. Bony along with soft tissue biopsy or in some cases amputated limb was received, and thorough gross examination of each lesion was done. Soft tissue of each biopsy was immediately fixed into 10% formalin and processed by paraffin embedding. Bone from each biopsy was kept for decalcification in 10% nitric acid. After that, fixation in 10% formalin, processing, section cutting and haematoxylin and eosin staining was performed.

Results

A histopathological study of various bone lesions was carried out at a teaching hospital from November 2016-November 2019. During these 3 years, total 60 cases were studied. Nonneoplastic lesions comprised 32 cases (53.33%), 21 cases (35%) had benign tumors and malignant tumors accounted for 7 cases (11.66%).

Non Neoplastic	Neoplastic		
	Benign	Malignant	
Osteomylitis-16	Osteochondroma-8	Mets -2	
TB	Osteoid osteoma- 4	Osteosarcoma -2	
osteomyelitis -8			
Aneurismal	Chondroblastoma-2	Ewing sarcoma-	
bone cyst- 5		2	
Nonossifying	Gaint cell tumor- 7	Chordoma-1	
fibroma-1			
Simple bone			
cyst- 2			
Total- 32	Total- 21	Total- 7	

Amongst non-neoplastic lesions. chronic osteomyelitis (17 cases, 53.13%) were commonest followed by tuberculous Osteomyelitis (8 cases, 25%) and aneurysmal bone cyst (5 cases, 15.62 %) while Osteochondromas (8 cases, 38.1%) was more common in the category of benign neoplastic lesions followed by giant cell tumour (7 cases, 33.33%). Osteoma (4 cases, 19%) and chondroblastoma (2 cases, 9.52%) were common neoplastic bone lesions. Among malignant accounts for 4 cases tumours, sarcoma (osteosarcoma 2, and Ewing's sarcoma 2) followed by metastatic carcinoma (2 cases), chordoma (1 cases).

Age	Non	Neo	Neoplastic	
Age (years)	neoplastic	Benign	Malignant	
< 20 years	10	8	1	19
21-40	9	5	3	17
41-60	8	7	1	16
>60	5	1	2	8

Bone lesions were more common in < 20 years age group (31.66%).

2020

Graph No 1: Age wise distribution of bone lesions

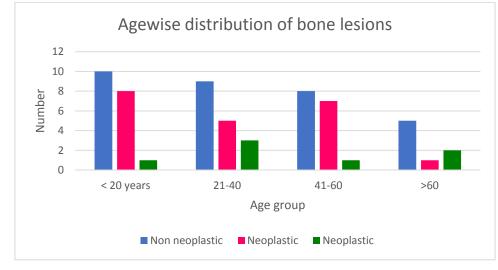

Table No 3: Sex distribution of bone lesion

Bone lesions	Non neoplastic	Neoplastic		Total
		Benign	Malignant	
Male	19	12	5	36
Female	13	9	2	24
Total	32	21	7	60

Males (36 out of 60 cases, 60%) were affected more commonly than females (24 out of 60 cases, 40%) with male to female ratio as 1.5:1.

Graph No 2: Sex distribution of bone lesion

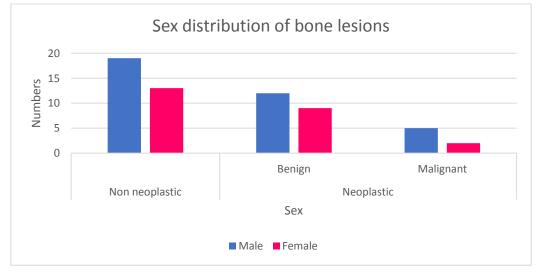

Table No 4: Site distribution of bone lesions

Location	Non neoplastic	Neoplastic	Total	
Femur	11	9	20	
Tibia	8	7	15	
Humerus	6	5	11	
Radius	4	3	7	
Ulna	2	2	4	
Small bones	1	2	3	
Total	32	28	60	
of hono logion is formur $(11/60)$ radius $(7/60)$				

The most common site of bone lesion is femur (11/60), radius (7/60), ulna (4/60), small bones (20/60), followed by tibia (15/60), humerus (3/60).

2020

Graph No 3: Site distribution of bone lesions

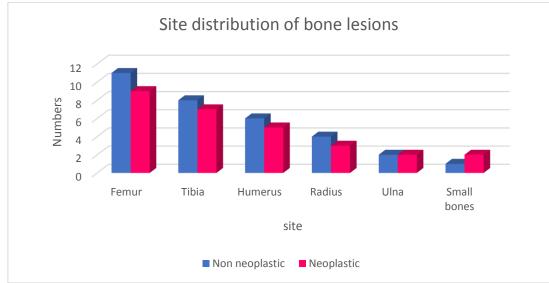

Osteomyelitis:

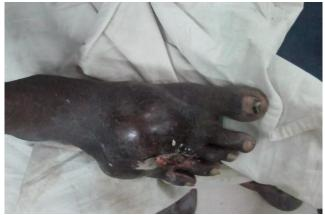

Fig No 1(A) (Osteomyelitis). Gross photograph of osteomyelitis of right foot.

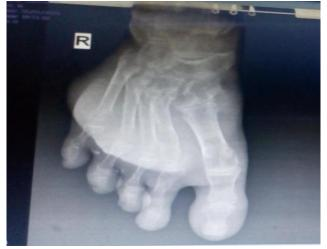

Fig No 1 (B) (Osteomyelitis). X ray of osteomyelitis of right foot.

Microscopy

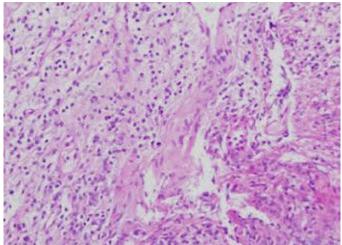

Fig No 1 (C) (Osteomyelitis) Section study shows inflammatory infiltrate comprised of lymphocytes, plasma cells along with fibrosis at places.

Osteosarcoma

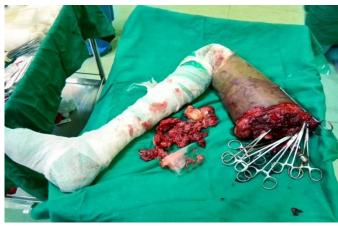

Fig No 2 (A) (Osteosarcoma). postoperative photograph high thigh amputation for osteosarcoma of proximal right femur.

2020

Microscopy

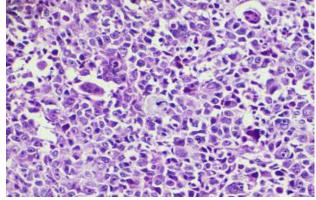

Fig No 2 (B) (Osteosarcoma). Section study shows atypical neoplastic hyperchromatic osteoblast along with giant cells and fibroblast.

Chondroblastoma

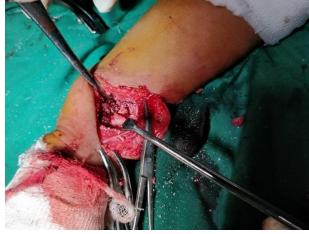

Fig No 3(A) (Chondroblastoma): intraoperative photograph of chondroblastoma of right distal radius.

Microscopy

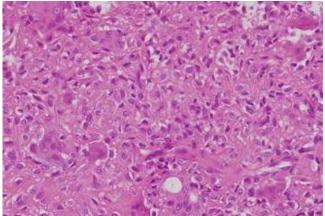

Fig No3 (B) (Chondroblastoma) . Section study shows polyhedral chondroblasts with abundant pink cytoplasm and variable pigment, well defined cell borders and hyperlobulated nuclei with grooves in mineralized, chicken wire matrix that surrounds chondroblasts along with giant cells.

Osteochondroma

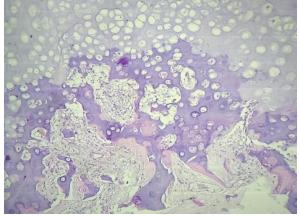

Fig No 4(B) (Osteochondroma) Section study shows mature hyaline cartilage with overlying fibrous perichondrium, transition between bone and cartilage cap resembles growth plate, showing endochondral ossification into mature bone.

Non ossifying fibroma

Microscopy



Fig No. 5 (Non ossifying fibroma). Section study shows fibroblastic spindle cells in whirled or storiform pattern, fibroblastic connective tissue background

Ewing sarcoma

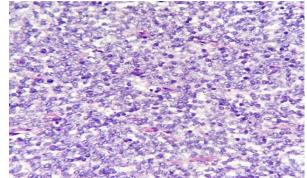

Fig No 6. (Ewing sarcoma). Section study shows sheets of small, round, uniform cells having round nuclei with indentations, small nucleoli with indistinct cell membranes and scant cytoplasm. At places few mitoses seen.

Tuberculous osteomyelitis

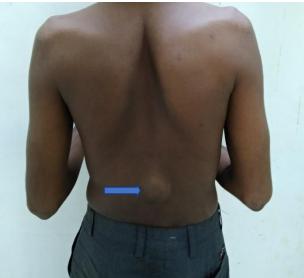

Fig No 7(A). photograph of pots spine showing bulge over lumbar spine(blue arrow).

Microscopy

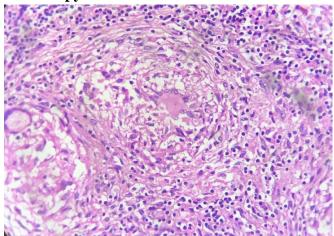

Fig No7 (B).(tuberculous osteomyelitis). Section study shows occasional granulomas composed of epithelioid cells and Langhans giant cells with surrounding lymphocytes.

Discussion

Table No 5: Comparison of Age wise distribution

 of bone lesions

Age (years)	V Manoja	Saadvi	Present
(years)	et al	Kethireddy et al	study
< 20	22	20	19
21-40	14	13	17
41-60	9	8	16
>60	5	5	8
Total	50	48	60

Bone lesions were more common in < 20 years age group (31.66%) which is similar with study

done by V manoja et al (44%), Saadvi Kethireddy et al (41.66%).

 Table No 6: Comparison of Sex distribution of bone lesions

Auther	Male	Female	Total
V Manoja et al	31	19	50
Saadvi Kethireddy et al	28	18	46
Modi D et al	68	34	102
Present study	36	24	60

Males (36 out of 60 cases, 60%) were affected more commonly than females (24 out of 60 cases, 40%) with M:F ratio as 1.5:1, which is similar with the study by V Manoja et al (M:F=1.6:1), Saadvi Kethireddy et al (M:F=1.6:1), Modi D et al (M:F=2:1).

Table No 7:	Comparison	of site	distribution	of
bone lesions				

Location	V Manoja	Saadvi	Present
	et al	Kethireddy et al	study
Femur	27(54%)	25(54.34%)	20(33.33%)
Tibia	12(24%)	11(23.9%)	15(25%)
Humerus	7(14%)	4(8.69%)	11(18.33%)
Radius	2(4%)	2(4.34%)	7(11.66%)
Ulna	1(2%)	2(4.34%)	4(6.66%)
Small bones	1(2%)	2(4.34%)	3(5%)
Total	50(100%)	46(100%)	60 (100%)

The most common site of bone lesion is femur (33.33%), which is similar with the study by V Manoja et al and Saadvi Kethireddy et al which shows most common site is femur (54% and 54.34% respectively.

Table	No	8:	Comparison	of	different	non-
neoplas	stic le	esior	ns of bone			

Saadvi Kethireddy1	V Manoja et al	Present study
et al	, manoja et al	Tresent study
osteomyelitis -7	Osteomyelitis -6	Osteomylitis- 16
Tuberculous osteomyelitis -4	Tuberculous osteomyelitis-3	TB osteomyelitis - 8
Aneurysmal bone cyst-3	aneurysmal bone cyst - 2	Aneurismal bone cyst- 5
Fibrous dysplasia- 2	Simple cyst- 1	Nonossifying fibroma-1
Simple cyst- 1	Fibrous dysplasia-1	Simple bone cyst- 2
Non-ossifying fibroma-1		
Total-18	Total-13	Total- 32

2020

In our study the most common non- neoplastic bone lesion is osteomyelitis (16/32), followed by tuberculous osteomyelitis (8/32), aneurysmal bone cyst (5/32), simple cyst (2/32), Non-ossifying fibroma (1/32).

Which is similar with study done by Saadvi Kethireddy1 et al the most common nonneoplastic bone lesion is osteomyelitis (7/18), followed by tuberculous osteomyelitis (4/18), aneurysmal bone cyst (3/18), fibrous dysplasia (2/18),simple cyst (1/13), Non-ossifying fibroma(1/18).

According to study done by V Manoja et al which shows the most common non- neoplastic bone lesion is osteomyelitis (6/13), followed by tuberculous osteomyelitis (3/13), aneurysmal bone cyst (2/13), simple cyst (1/13), fibrous dysplasia (1/13).

Table No 9: Comparison of different benigntumors of bone

Saadvi Kethireddy1 et al	V Manoja et al	Present study
Giant cell tumor -12	Osteochondroma- 22	Osteochondroma- 8
Osteochondroma -6	Osteoclastoma-10	Giant cell tumor – 7
Osteoma- 3	Osteoid osteoma-1	Osteoid osteoma- 4
Chondroblastoma-2	Enchondroma-1	Chondroblastoma-2
Enchondroma- 2		
Total-25	Total-34	Total-21

According to our present study the most common benign neoplastic tumor is osteochondroma (8/21) which is similar with the study done by V manoja et al which shows osteochondroma (22/34). Study by Saadvi Kethireddy1 et al shows most common benign tumor is giant cell tumor (12/25).

 Table No 10: Comparison of different malignant tomors of bone

Saadvi Kethireddy1 et al	V Manoja et al	Present study
Osteosarcoma -2	Osteosarcoma-1	Osteosarcoma -2
Ewing's sarcoma-1	metastasis- 1	Metastasis -2
	Ewing's sarcoma-1	Ewing sarcoma-2
		Chordoma-1
Total- 3	Total- 3	Total- 7

Our present study shows osteosarcoma, ewing's sarcoma and mets (2 cases each) followed by

chordoma which is similar with the study done by osteosarcoma (2/3) and osteosarcoma (1/3).

Conclusion

The most common lesions are non neoplastic followed by benign neoplastic tumors then malignant neoplastic tumors. Out of all the bone lesions osteomyelitis found to be most common. The most common site involved is femur. Bone lesions are more common in male than female. The histopathological examination is the gold standard to diagnose bone lesion when it is combined with relevant history and clinical data.

Reference

- Rhutso Y, Laishram RS, Sharma LD, Debnath K. Histopathological evaluation of bone tumors in a tertiary care hospital in Manipur, India. J Med Soc 2013;27:135-9.
- Modi D, Rathod GB, Delwadia KN, Goswami HM. Histopathological study of bone lesions – A review of 102 cases. IAIM 2016;3:27-36. Back to cited text no.
- Rafiq M, Tanwani AK. Spectrum of bone lesions at Pakistan institute of medical sciences. J Islamabad Med Dent Coll 2012;2:69-71.
- 4. Bonetumor.org, (internet), Massachusetts, Henry Degroot, Bone metastasis, Available from, Accessed on 20-11-2015.
- Obalum DC, Giwa SO, Banjo AF, Akinsulire AT. Primary bone tumours in a tertiary hospital in Nigeria a 25 year review. Nigerian Journal of Clinical Practice. 2009 Jun;12(2):169–172.
- Saadvi Kethireddy1, K. Raghu2, K. P. A. Chandra Sekhar3. Histopathological Evaluation of Neoplastic and Non-Neoplastic Bone Tumours In A Teaching Hospital. J. Evolution Med. Dent. Sci./eISSN- 2278-4802, pISSN- 2278-4748/ Vol. 5/ Issue 86/ Oct. 27, 2016.
- 7. V Manoja, Divya Chevakula, K Suresh. Histopathological evaluation of bone

lesions: A retrospective institutional study. Med Pulse International Journal of Pathology. October 2019; 12(1): 01-04.

- Dr. Shubhi Sharma, Dr. Nandita P. Mehta Histopathological Study of Bone Tumors, Ahmedabad, Gujarat, India, International Journal of Science and Research, Volume 4 Issue 12, December 2015.
- F.B. Abdulkareem et al, Pathological study of Bone Tumors at National Orthopedic Hospital, Lagos Nigeria, West African Journal of Medicine.
- Negash BE, Admasie D, Wamisho BL, Tinsay MW, bone Tumors at Addis Abbas University Ethiopia, Agreement Between Radiological and Histopathological Diagnosis – A 5 year analysis at Black Lion Teaching Hospital, Malawi Med J 1:62-5.

2020