www.jmscr.igmpublication.org Index Copernicus Value: 79.54

ISSN (e)-2347-176x ISSN (p) 2455-0450

crossref DOI: https://dx.doi.org/10.18535/jmscr/v7i5.14



# Composite Pheochromocytoma- A Case Report

Authors

# P. Divya<sup>1</sup>, M. Mounika<sup>2</sup>, S.Sharath Chandran<sup>3</sup>, B. Krishnaswamy<sup>4</sup>, Rehana Tippoo<sup>5</sup>, P. Viswanathan<sup>6\*</sup>

<sup>1,2</sup>Post Graduate in Pathology, Department of Pathology, Rajah Muthiah Medical College and Hospital, Annamalai University, Annamalainagar, Chidambaram- 608002

<sup>3</sup>Associate Professor in Urology, Rajah Muthiah Medical College and Hospital, Annamalai University, Annamalainagar, Chidambaram-608002

<sup>4</sup>HOD & Professor in Pathology, Department of Pathology, Rajah Muthiah Medical College and Hospital, Annamalai University, Annamalainagar, Chidambaram-608002

<sup>5,6</sup>Professor in Pathology, Department of Pathology, Rajah Muthiah Medical College and Hospital, Annamalai University, Annamalainagar, Chidambaram- 608002

\*Corresponding Author

# P. Viswanathan

Professor in Pathology, Department of Pathology, Rajah Muthiah Medical College and Hospital, Annamalai University, Annamalainagar, Chidambaram- 608002.

Email: drpviswanathan2014@gmail.com, Mobile: 9865038041

#### **Abstract**

Pheochromocytoma originates from primitive neuroectodermal cell rest in adrenals and other paraganglion structures. The term composite pheochromocytoma is used in reference to pheochromocytoma where there are other components resembling neuroblastoma, ganglioneuroblastoma, ganglioneuroma and spindle cell sarcomatous tumour coexist. Here a 61 year old man with pheochromocytoma of right adrenal gland along with tumour component of MPNST-malignant peripheral nerve sheath tumour co-exist (Composite pheochromocytoma) is being presented. The patient presented with left flank pain of one month duration along with complaints of Insomnia, anxiety, palpitation and persistent constipation of short duration.

**Keywords:** Pheochromocytoma, Composite Pheochromocytoma, Adrenal gland tumor.

#### Introduction

The adrenal medulla is made up of polyhedral cells arranged in cords or clumps. The adrenal medullary cells derive from neural crest cells. Medullary cells are innervated by cholinergic preganglionic nerve fibres that reach the gland via splanchnic nerves. Medullary parenchymal cells accumulate and store their hormone products in

prominent dense secretory granules 150-350nm in diameter.<sup>1</sup>

Histologically these cells and granules have a high affinity for chromium salts (chromaffin reaction) and thus are called chromaffin cells and contain chromaffin granules.

Adrenal Pheochromocytoma arises from the chromaffin cells of adrenal medulla. Peak

# JMSCR Vol||07||Issue||05||Page 80-85||May

incidence seen in the  $5^{th}$  decade. 10% of the cases are familial.

Pheochromocytoma are functional tumors with presentation that varies both morphologically and clinically.

The familial cases can be of the following types: MEN2A & 2B (40% cases) - Multiple endocrine neoplasia

#### MEN 2A

- Parathyroid hyperplasia
- Medullary thyroid carcinoma
- Pheochromocytoma

#### MEN 2B

- Mucosal neuromas
- Marfanoid body
- Medullary thyroid carcinoma
- Pheochromocytoma

# Von Recklinghausen disease (1%-5%)

Neurofibromatosis-1

# Von Hippel-Lindau disease (10%-20%)

Familial cerebello retinal angiomatosis

As the cell of origin is the primitive neuroectodermal cell, they can differentiate in to various morphological pattern. These lesions can also have tissue pattern of other neurological tumours.

More rarely complex tumorswhere pheochromocytoma with foci of neuroblastoma, ganglioblastoma, ganglioneuroma or malignant peripheral nerve sheath sarcoma exist.<sup>3</sup>

# **Case Report**

A 61 year old man presented to the hospital with the complaints of left flank pain of one month duration. Patient also had complaints insomnia, anxiety and palpitation. There was a past history of difficulty in passing stools and vomiting for past one week. Being a diabetic for past 4 years, he was on regular treatment and follow up.

The general examination did not reveal any evidence of eitherany café au lait spots or neurofibromatosis.

Serum cortisol was  $43.290\mu g/dl$ , the reference being  $10\text{-}20~\mu g/dl$ . All other parameters are within normal limits.

The CT imaging showed multiple enlarged, enhancing soft tissue lesions noted along the walls of left renal pelvis with extrarenal extension.

### **Macroscopy**

**Two containers were received;** container-1 has an already partially cut open nephrectomy specimen measuring 12x12x4 cm. On C/S grey/white areas measuring 7x5cm are identified.

At one end cystic area measuring 5x2x2cm is identified.

Container-2 labelled as left suprarenal mass has a single grey/white grey/black soft tissue mass measuring 5x3x2cm.On C/S grey/yellow,grey/ white areas are identified.

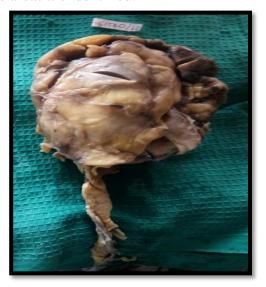

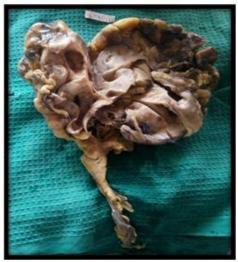

Fig. 1(a,b) Nephrectomy Specimen& cut section

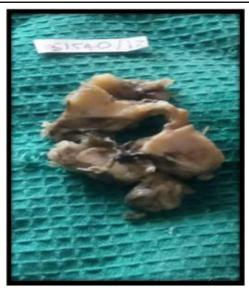

Fig. 2 Suprarenal Mass

# Microscopy: (Fig-3 to 15)

The suprarenal mass had remnants of adnexal cortex along with a tumor-Fig4. The tumour cells are markedly pleomorphic and anaplastic in nature. The cells are arranged in a resting pattern (zellballen appearance namely polygonal cells arranged in small nests) -fig 5-8 and vague trabecular pattern-fig5. Individual cells appear larger with eosinophilic inclusions. Also seen are elongated spindle shaped cells with prominent hyperchromatic plump nuclei with cytoplasm arranged in sweeping bundles. There are frequent mitotic figures and tumour giant cells. Also seen are elongated spindle shaped cells with wavy nuclei and tapering cytoplasmic membrane. invasion embolization Vascular and presentFig16.Areas of haemorrhage is also seen. Capsular invasion is present.

Multiple sections studied from the kidney reveal spindle celled neoplasm similar to that seen in adrenal gland along with extensive areas of hemorrhagic necrosis. The rest of the kidney exhibits features of end stage renal disease Fig19.

Histological Features are Consistent with the Diagnosis of Pheochrocytoma with Malignant Peripheral Nerve Sheath Tumor (Composite Pheochromocytoma)

ICDO C74.9/M-8700

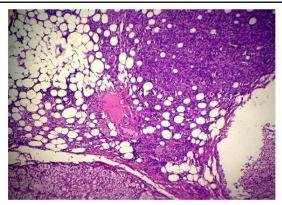

**Fig 3:** Tumour cells infiltrating the neighbouring areas. Portion of pheochromocytoma is also present.

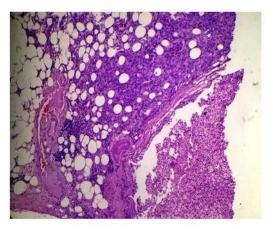

**Fig 4:** Tumour cells infiltrating the neighboring areas. Portion of pheochromocytoma is also present

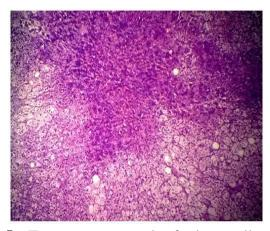

**Fig 5:** Tumour composed of clear cells cells arranged in sheets; there are also areas, where hyperchromatic tumour cells arranged closely, where vague trabecular pattern is noticed.

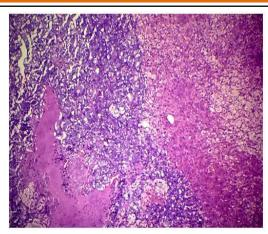

**Fig 6:** Pheochromocytoma, where part of the tumour contain clear cells and the rest of the areas showing trabecular pattern

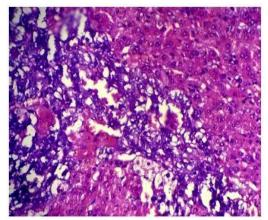

**Fig 7:** Tumour cells arranged in trabecular pattern .Clear tumour cells with necrotic areas

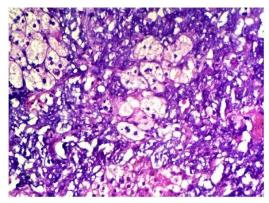

**Fig 8:** Anaplastic tumour cells along with clear cells containing hyaline globules Clear tumour cells with, some of which contain eosinophilichyaline globules

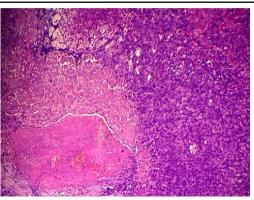

**Fig 9:** Primitive tumour cells arranged in sheets, with an occasional area exhibiting pseudo rossetes; areas of coagulation necrosis are also present.

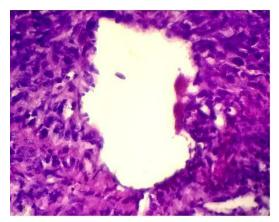

Fig10: Pseudorosette formation

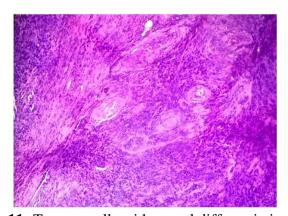

Fig 11: Tumour cells with neural differentiation

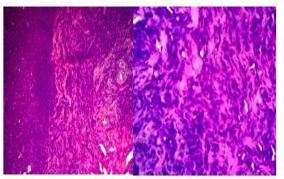

**Fig 12:** A portion of the tumour, where closely packed, primitive hyperchromatic cells along with a partially differentiated spindle shaped cells with an elongated spindle shaped cells with wavy nucleus and tapering cytoplasmic membrane arranged as sweeping bundles.

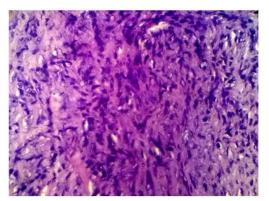

Fig 13: Markedly anaplastic tumour cells





Fig-14: IHC-Neurofilament-Positivity

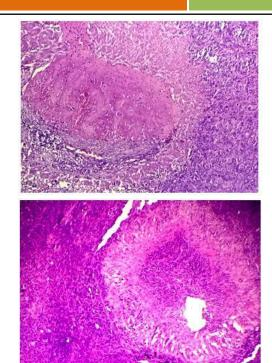

**Fig 15:** A blood vessel with an organized thrombus; thrombus contain tumour cells

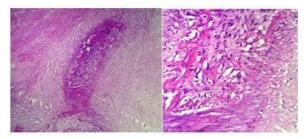

**Fig 16:** Kidney –Extensive fibrosis, where a vessel is filled with thrombus along with tumour cells.

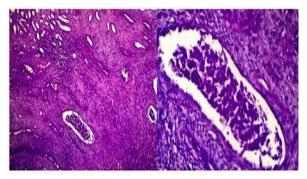

**Fig 17:** Kidney- a blood vessel with tumour emboli. A blood vessel filled with thrombus containing tumour cell

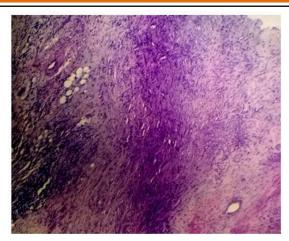

Fig 18: Anaplastic tumour cells in the kidney

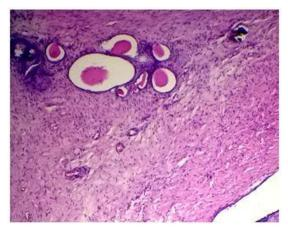

**Fig 19:** Thyroidization seen in End Stage Renal Failure

## **Discussion**

Composite pheochromocytoma refers pheochromocytoma that has a component resembling neuroblastoma, ganglioneuroblastoma, ganglioneuroma or even rarely a malignant peripheral nerve sheath tumour (MPNST; malignant schwannoma). A case of bilateral pheochromocytoma-MPNST has been reported in a patient with von Recklinghausen disease.2Based on the relatively few cases reported to date, the presence of areas resembling neuroblastoma or ganglioneuroblastoma does not necessarily indicate a poorer prognosis and the biologic behavior of these tumours may be as difficult to predict that of more traditional pheochromocytomas. A recent study compared composite pheochromocytoma with cases of ordinary pheochromocytoma and neuroblastoma and found the composite tumors to have features

(recurrence, N-myc amplification, mortality) closer to those of ordinary pheochromocytoma than neuroblastoma. Therefore it is suggested that composite pheochromocytoma may be regarded as a histologic variant of classic pheochromocytoma. Immunohistochemistry done for identification of neural elements in pheochromocytoma which showed focal positivity. Fig-14.

#### Conclusion

A 61 year male presented with constipation and mass on the left flank on surgery found to be a renal and suprarenal mass. Histologically a composite pheochromocytoma with infiltration in the kidney was identified. The post-operative follow up is uneventful.

## Acknowledgement

The authors acknowledge the technical support given by Dr. Nirmal Madhavan Professor and Head Oral Pathology, Rajah Muthiah Dental College, Annamalai University

#### References

- 1. Ernest E. Lack, Tumors of the adrenal glands & extra adrenal Paraganglia. AFIP atlas of tumor pathology series 4.2009,241-260.
- 2. Christopher D.M. Fletcher, Diagnostic Histopathology of Tumors, 4<sup>th</sup> edition, volume 1,1307-1314.
- 3. Weidner, Cote, Suster, Weiss, Modern Surgical Pathology, volume 2,1765-1772.
- 4. Shawa H, Elsayes KM, Jawadi S, Sircar K, Jimenez C, Habra MA. Clinical and radiological featuires of pheochrmocytoma / ganglioneuroma composite tumours: a case series with comparative analysis. Endocr Pract.2014;20:864-869.
- 5. Rao RN, Singla N, Yadav K. Composite pheochromocytoma-ganglio neuroma of the adrenal gland: A case report with Immuno histochemical study. Urology Annals. 2013; 5: 115-118.