www.jmscr.igmpublication.org Index Copernicus Value: 79.54

ISSN (e)-2347-176x ISSN (p) 2455-0450

crossrefDOI: https://dx.doi.org/10.18535/jmscr/v7i3.48



Case Reports

Malignant mixed Mullerian tumour (MMMT) of uterus: Rare and aggressive Tumor

Authors

Dr Anbu Chandrasekaran¹, Dr Ashutosh Kumar², Dr Tarun Kumar³, Dr Ashok Chauhan⁴, Dr Paramjit Kaur⁵, Dr Anil Khurana⁶

^{1,2,3}Department of Radiotherapy, Pt. B.D. Sharma PGIMS, Rohtak, Haryana, India ^{4,5,6}Department of Radiotherapy, Pt. B.D. Sharma PGIMS, Rohtak, Haryana, India

Introduction

A malignant mixed Mullerian tumour (MMMT), also known as uterine carcinosarcoma (UC). MMMT is an extremely rare and very aggressive tumour, comprising only 1-2% of uterine neoplasms¹. In the United States, the annual incidence of uterine sarcomas is about 2 per 100,000 women; more than 50% of these are MMMTs. MMMT have a poorer prognosis than those with uterine carcinoma. Five-year survival rates of patients with MMMT that range between 33% and 39%.2 Most of women are postmenopause, especially between the 6th and the 7th decade.³ Risk factors of MMMT are nulliparity, obesity, advanced age, exposure to exogenous oestrogens, pelvic irradiation, and long-term use of tamoxifen. 4,5,6 MMMT is responsible for 15% of deaths from uterine malignancy. More than 50% of MMMT patients present with advancedstage disease.8. MMMT recently classified high-grade endometrial carcinoma. 9,10 MMMT are characterized by both a carcinomatous (eg, endometriod, serous, and clear cell) and a sarcomatous component, and the sarcoma can contain either homologous (eg, fibrosarcoma,

leiomyosarcoma) or heterologous, nonnative (eg, rhabdomyosarcoma and osteosarcoma) elements. Prognostic factors of MMMT are surgical stage, lymphovascular space invasion (LVSI), depth of myometrial invasion, tumor histology, and patient age.¹¹

Since MMMTs are extremely rare and there is a paucity of data, we conducted the present study to analyse the outcome of this type of tumour. Here we report two cases of malignant mixed Mullerian tumor of the uterus with homologous elements.

Case Reports

1) A 70 years old female patient presented with chief complaint of Postmenopausal bleeding. CECT-Abdomen shows a large fluid filled collection with homogenous wall in pelvis. Total Abdominal Hystrectomy (TAH) with Bilateral Salpingo Ophrectomy (BSO) was done. Post oprative Histopathological examination (HPE) shows malignant mixed Mullerian tumor (high grade (Image-1 & 2)) with Lympho Vascular Space Invasion (LVSI). Patient received adjuvant Radiotherapy 50Gy/25Fr/5 week to pelvis by Antero-Posterior(AP)/Postero-Anterior (PA) Field

JMSCR Vol||07||Issue||03||Page 267-269||March

f/b Supplementary Radiotherapy 16Gy/8Fr with reduced field size to pelvis Instead of Brachytherapy by Cobalt 60 machine. Despite these efforts patient developed Omental metastasis on follow up.

2) A 70 years old female patient presented with chief complaint of discharge P/V and postmenopausal bleeding. CECT-Abdomen shows enlarged uterus with endometrial thickening along with moderate ascites and minimal omental thickening. TAH with BSO was done. Post op HPE shows malignant mixed Mullerian tumor. One out of 20 pelvic LN show metastatic deposits. In view of poor general condition and advanced age she was not offered adjuvant therapy. Patient is kept on close follow up with symptomatic and supportive management.

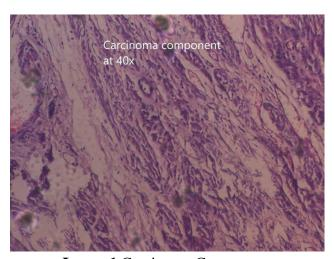

Image 1 Carcinoma Component

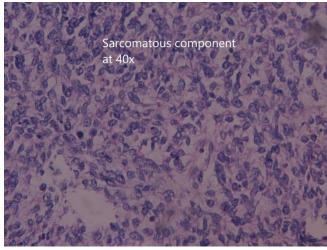

Image 2 Sarcomatous component

Discussion of Treatment

The principal treatment for MMMT of the uterus is surgery, but the high rates of both local and distant relapse after surgery have demonstrated the need for effective adjuvant therapies. Surgery, hysterectomy bilateral including and salpingooopherectomy with surgical staging, is the mainstay of treatment of malignant mixed Mullerian tumour (MMMT)¹¹. Indication of adjuvant radiation therapy for the treatment of carcinosarcoma are post-operative residual disease or surgical inaccessible sites as well as lymph node status. 12 Postoperative External Beam Radiotherapy Therapy (EBRT) + Brachytherapy (BT) combination is associated with an overall survival advantage in malignant mixed Mullerian tumour (MMMT).¹³ External beam radiation therapy improves locoregional control in all stages.¹⁴ Radiation therapy to be given in doses of 50-60 Gy to the pelvis.¹²

Conclusion

In conclusion, MMMTs are a rare and aggressive tumour of the uterus with poor prognosis so clinician should have a high index of suspicion of MMMT in postmenopausal patients and there is need to evaluate role of adjuvant radiation therapy for aggressive nature of tumor..

Reference:

- 1. Nashar SA, Mariani A. Uterine carcinosarcoma. Clin Obstet Gynecol. 2011;54(2):292–304.
- 2. Callister M, Ramondetta LM, Jhingran A, Burke TW, Eifel PJ. Malignant mixed Müllerian tumors of the uterus: analysis of patterns of failure, prognostic factors, and treatment outcome. Int J Radiat Oncol Biol Phys. 2004 Mar 1;58:786-96.
- 3. Ramondetta LM, Burke TW, Jhingran A, et al: A phase II trial of cisplatin, ifosfamide, and mesna in patients with advanced or recurrent uterine malignant mixed müllerian tumors with evaluation of

JMSCR Vol||07||Issue||03||Page 267-269||March

- potential molecular targets. Gynecol Oncol 2003;90:529–536.
- 4. De Jong RA, Nijman HW, Wijbrandi TF, Reyners AK, Boezen HM, Hollema H: Molecular markers and clinical behavior of uterine carcinosarcomas: focus on the epithelial tumor component. Mod Pathol 2011;24:1368–1379.
- 5. Arora P, Rao S, Khurana N, Talwar D, Tanwar R: Malignant mixed Müllerian tumor of broad ligament with synchronous ovarian and endometrial carcinoma: a rare association. J Cancer Res Ther 2011;7:88–91.
- 6. Kuyumcuoğlu U, Kale A: Homologous type of malignant mixed Müllerian tumor of the uterus presenting as a cervical mass. J Chin Med Assoc 2009;72:533–535.
- 7. Artioli G, Wabersich J, Ludwig K, et al. Rare uterine cancer: carcinosarcomas. Review from histology to treatment. Crit Rev Oncol Hematol. 2014;94:98-104.
- 8. Magnuson WJ, Petereit DG, Anderson BM, et al. Impact of adjuvant pelvic radiotherapy in stage I uterine sarcoma. Anticancer Res. 2015;35:365-370.
- 9. Cantrell LA, Blank SV, Duska LR. Uterine carcinosarcoma: a review of the literature. Gynecol Oncol. 2015;137:581-588.
- 10. Koh WJ, Abu-Rustum NR, Bean S, et al. NCCN Guidelines Uterine Neoplasms, Version 2.2016.
- 11. Gunther JR, Christensen EN, Allen PK, Ramondetta LM, Jhingran A, Fleming ND, Euscher ED, Lu KH, Eifel PJ, Klopp AH. Role of Radiation Therapy in the Multidisciplinary Management of Uterine Carcinosarcoma. Int J Gynecol Cancer.2018 Jan;28: 114-121.
- 12. Singh R. Review literature on uterine carcinosarcoma. J Cancer Res Ther. 2014 Jul-Sep; 10:461-8.

- 13. Stokes WA, Jones BL, Schefter TE, Fisher CM. Impact of radiotherapy modalities on outcomes in the adjuvant management of uterine carcinosarcoma: A National Cancer Database analysis. Brachytherapy. 2018 Jan -Feb; 17:194-200.
- 14. Gunther JR, Christensen EN, Allen PK, Ramondetta LM, Jhingran A, Fleming ND, Euscher ED, Lu KH, Eifel PJ, Klopp AH. Role of Radiation Therapy in the Multidisciplinary Management of Uterine Carcinosarcoma. Int J Gynecol Cancer. 2018 Jan; 28:114-121.