2018

www.jmscr.igmpublication.org Impact Factor (SJIF): 6.379 Index Copernicus Value: 79.54 ISSN (e)-2347-176x ISSN (p) 2455-0450 crossrefDOI: https://dx.doi.org/10.18535/jmscr/v6i9.17



Journal Of Medical Science And Clinical Research An Official Publication Of IGM Publication

A Clinicopathological Study of Placenta in Health and Maternal Diseases

Authors

Shilpa Jawahar Patil, Shantilal Mohanlalji Sisodia, Bharat Ankush Ghodke* *Corresponding Author

Bharat Ankush Ghodke

Flat No-25, 6th Floor, Parijat CHS, Bldg No-MN-1, Kashish Park, LBS Marg, Thane-West, 400604, India Email: *dr_b_ghodke@yahoo.co.in*

Abstract

Background: Our Aim was to study the frequency of maternal diseases along with gross and microscopic findings in placenta of normal term pregnancy& also pregnancy with complications

Methods: A two years prospective study of all the placenta received was sent for histopathological examination, where sections from membrane, umbilical cord & serial section from placental cotyledon were processed which were stained with Hematoxylin and Eosin stain for routine purpose. Special stains like PAS and Masson's trichome were used whenever indicated.

Result: The most common risk factor is hypertension 31/143 (21.08%) followed by fever 20/143 (13.9%), diabetes 5/143 (3.4%), Infectious causes like varicella, hepatitis HIV, VDRL were observed. Among the HIV positive cases, chorioamnionits is present in 100% cases, deciduitis in 75%, perivillous fibrin 75% and calcification in 25% cases. In pregnancies with poor foetal outcome of which the most common is IUGR 39/143 (27.3%), followed by IUFD and still births 30/143 (21.6%).

Conclusion: Most common pregnancy related risk factor was hypertension ,followed by

maternal fever. The histological lesions in descending order were Chorioamnionitis 17 out of 30 cases (56.6%), infarct 11 out of 30 cases (36.6%), deciduitis 10 out of 30 cases (33.3%), fibrinoid necrosis 9 out of 30 cases (30%), funisitis 7 out of 3(23.3%) also present were Inflammation of membrane, cord and decidua which led to uteroplacental insufficiency and poor pregnancy outcome. Examination of placenta is essential for the histological diagnosis of the disease which may not be suspected by the obstetrician **Keywords:** Placenta, histopathology, foetus, hematoxylin.

Introduction

Placenta is the term derived from Latin word that translates as "FLAT CAKE".

It is site at which mother and foetus interface. Therefore maternal or foetal disorders can affect placenta. Conversely any placental anomaly can affect maternal and foetal health. Examination of placenta is useful to evaluate the aetiology associated with an adverse pregnancy outcome, the formulation of a plan of management for future pregnancies, the capability to predict the risk for long-term neonatal neurodevelopment problems, and medical–legal risk assessment of an adverse pregnancy outcome.¹ The placenta provides oxygen and nutrients to the foetus, and removes carbon dioxide and other waste products. It protects the foetus against certain xenobiotic molecules, infections and maternal diseases. It metabolises a number of substances and can release metabolic products into maternal and

foetal circulations. In addition, it produces different hormones that are released in both the maternal and foetal circulations affecting pregnancy, metabolism, foetal growth, parturition and other functions. Many changes occur in the placenta during gestation that helps to maintain the demand and supply balance of oxygen and nutrients to the foetus. During intrauterine life foetus, membranes, umbilical cord and placenta form an organic whole. Disease of any of these parts have effect on other ².

The interest in placental pathology has increased due to Infertility, delayed child bearing, and unexpected outcome of pregnancy .Those affected individuals want an explanation and assessment of the outcome of future pregnancy and its risk. The examination of placenta both macroscopically and microscopically can show changes that may help in the immediate and later management of both mother and infant.

Materials and Methods

The present study is two years prospective study conducted in the Department of Pathology of a tertiary care hospital. All the placenta were received in the Department of Pathology after proper documentation. Histopathological number was given. All the relevant clinical details like age, parity, obstetric history, medical history, physical examination, radiological examination were noted. All the related foetal and placental risk factors were analyzed and documented. The placenta disc was examined, all the dimensions of the disc were noted foetal and maternal surface is examined for any abnormality or lesions. The membranes are trimmed and the cord is separated and disc weight are noted. The cord is examined for length, insertion and other abnormality. The membranes are examined for colour, transparency, insertion. Serial section were taken at 0.5-1 cm intervals leaving the foetal tissue and the parenchyma was examined for fibrin, infarcts and calcifications. Then the placenta is subjected to fixation and section for histopathological examination were taken next day. Two rolls of

membranes including the rupture site were submitted. Section from cord was submitted. Two section of the placental disc from the central part were submitted. More sections were taken if any gross abnormality was noted. In twin placenta 'T' zone sections were taken for histological examination. Hematoxylin and Eosin stain was used for route in purpose. Special stains like PAS and Masson's trichome were used whenever indicated.

Result

Age wise, Majority of the mothers were in the age group of 21-30 years 103/143 (72.0%). None of them was above 40 or below 15. The maternal risk factors associated with pregnancy. The most common risk factor is hypertension 31/143 (21.08%) followed by fever 20/143 (13.9%), oligohydraminos 8/143 (5.4%), diabetes 5/143 (3.4%), APH 6/143 (4.08%) Infectious causes like varicella, hepatitis HIV, VDRL were observed. Cases with maternal cardiac diseases 3/143 (2.04%) were observed. Lesions of placenta in full asymptomatic cases were found term as calcification in (26%) cases, perivillous fibrin (23%), increased syncytial knots in (13%), infarct (10%) cases. Placental lesions in hypertensive pregnancies were increased syncytial knots in 87% cases, cytotrophoblastic hyperplasia in 25%, fibrinoid necrosis in 22%, infarct 42%, calcification 22%, MCVP 10%, chorioamnionitis in 74%. Placental lesions in oligohydraminos were increased syncytial knots in 75%, deciduitis in 50%, perivillous fibrin in 50%, infarct in 25%, fibrinoid necrosis 38% and chorioamnionitis in 50% cases. Placental lesions in diabeteswere studied and observed as thick basement membrane in 60%, increased syncytial knots in 100%, perivillous fibrin 60%, and chorangiosis in 40% and fibrinoid necrosis in 20%. Among the HIV positive cases, chorioamnionits is present in 100% cases, deciduitis in 75%, perivillous fibrin 75% and calcification in 25% cases. Among the fever cases, increased syncytial knots seen in 24%, deciduitis 81%, perivillous fibrin 33%,

2018

calcification 33%, chorioamnionitis 43%, infarct 5%, villitis 5% cases. We also studied pregnancies with poor foetal outcome. The most common is IUGR 39/143 (27.3%), followed by IUFD and still births 30/143 (21.6%). Preterm deliveries were 23/143(16%), twin pregnancies seen were 7/143 (4.9%).Babies with congenital anomaly were 6/143(4.2%). One case of triplet pregnancy also seen 1/143(0.7%) and post term delivery 4/143 (2.79%). The most common maternal risk factor associated with IUGR is Hypertension in 12/39 cases (30.76%) and least common cases are of PROM, APH, RVD ,HEV (2.5%). Microscopic lesions associated with IUGR were deciduitis being the most common 25/39 (64.10%), followed by chorioamnionitis 20/39 (51.2%), perivillous fibrin, calcification were seen in14/39 cases (35.89%). The least common lesion seen is chorangiosis 1/39 (2.6%). The most common maternal risk factors associated with still births and IUFD are hypertension 14/ 30(46.6%) and common were RVD, BOH. least Rh incompatibility, varicella infection 1/30 (3.3%). The commonest histological lesions associated still with IUFD and births seen are chorioamnionitis 17/30 (56.6%), infarct 11/30 (36.6%), deciduitis 10/30 cases (33.3%), perivillous fibrin 9/30 (30.0%), fibrinoid necrosis of villi 9/30 (30.0 %), calcification 4/30 (13.3%) and Least common is single umbilical artery 1/30(3.3%).

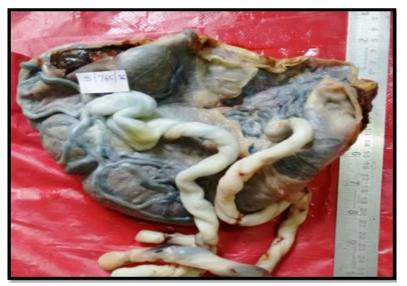

Fig 1: Gross photograph of monochorionic diamniotic placenta with inter veining membrane

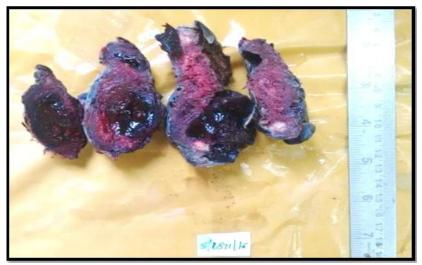

Fig 2 : Gross photograph of retroplacental hematoma

2018

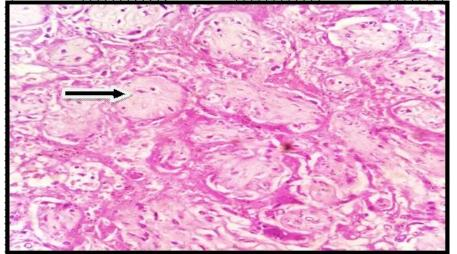

Fig 3: Microphotograph showing fibrinoid necrosis of villi



Fig 4: Gross photograph of chorangioma, cut surface yellowish brown. no areas of haemorrhage or necrosis seen

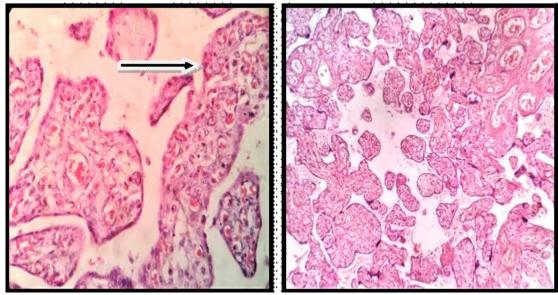

Fig 5: Microphotograph showing chorangiosis more than 10 vessels in more than 10 villi (HE 10x) right and (HE 40x) left showing >10 vessels

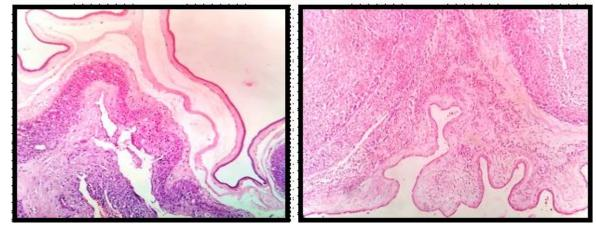

Fig 6: Microphotograph chorioamnionitis (HE 40x) right (stage I) and (stage II) (HE 40x) Left

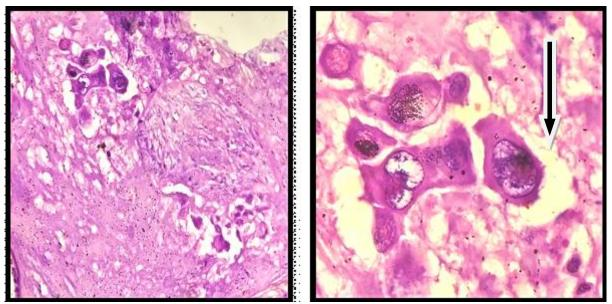

Fig 7: Microphotograph showing CMV deciduitis. The cell are markedly enlarged as compared to other decidual cells and shows inclusionsH(HE 20x) right and (HE 40x) left

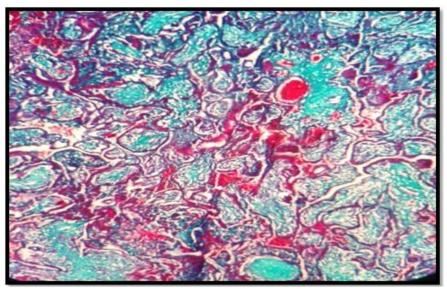

Fig 8: Microphotograph showing increased perivillous fibrin and stromal fibrosis, stained green which is due to increased collagen (40x Masson's Trichrome)

Discussion

This study was carried out at the tertiary care hospital.146 placentas were studied from 143 mothers.

Gross examination of the placentas in hypertensive pregnancies showed decreased placental weight (274 g) and diameter, marginal insertion of the cord, retroplacental hematoma, infarcts. The severity of findings were increased with increase in severity of the disease. Microscopic lesion observed in our study were increased syncytial knots, cytotrophoblastic hyperplasia, infarcts, increased perivillous fibrin, increased calcification, fibrinoid necrosis of the villi, medial coat proliferation of vessels.

The findings correlate to that of the study performed by Majumdar S et al $(2005)^3$ and Kurdukar et al $(2007)^4$

	Majumdar S et al. (2005)	Kurdukar et al (2007)	Present study
Mean placental weight	Normal group-485.5g and	In normal group 475 g	In normal group 513 g and in PIH it
	PIH 399g.Plscental	and in mild 423.4g, in	is 274 g and in eclampsia it is 140g.
	weight decreased in PIH	severe 90.2, eclampsia	
		364.	
Mean foetal weight	Normal group 2800g	Normal group 2800 g and	Normal group 2935 g and in PIH it
	while in PIH 2040g	in mild PIH 2460g,severe	is 1109 g,in eclampsia it is 782g.
		1960g and eclampsia	
		1740g.	
Marginal insertion of the	Normal group 5.2 and in	-	Normal group 5.8 and in PIH group
cord (in percentage)	PIH group 20		11
Retroplacental hematoma	-	mild PIH, 2 out of 23 i.e	Mild PIH 2/31 cases i.e 6.45% and
		8.69 %, in severe 2 out of	in eclampsia 3/31 9.6%
		16 i.e 12.5 %, eclampsia	-
		2 out of 10 i.e 20 %.	
		Retroplacental	

Table: Comparative Study of Gross Features in PIH

Table: Comparative Study of Microscopic Features in PIH

	Majumdar S et al. (2005)	Kurdukar et al(2007)	Present study
Syncytial knots	Significant increase seen	8% in severe PIH and	87% in PIH and 100% in
	27 %	100% in eclampsia	eclampsia
Placental Infarcts	hypertensive group shows	Mild PIH 3/23 13%	13/31 cases showed areas
	significant increase	,severe PIH 7/16	of infarct i.e 41.9 %
	i.e16.5%	43.7%,eclampsia 4/10	cases.
		40% cases	
Cytotrophobalstic	Increased i.e18.82 % in	Mild PIH 20%, severe	Increased in PIH group
proliferation	PIH group	39.13% and in eclampsia	i.e.25.8% .
-		30%	
Fibrinoid necrosis	11.3% of the villi	3% of the villi	25 % of the villi
Calcification	in PIH group 12.6%	-	22 %i n PIH group
Medial coat proliferation	13% in PIH cases	-	9.7 % cases showed
of the vessels			changes all in eclampsia

The perinatal outcome in cases of PIH observed is 10/31 cases showed NICU admission (32.2%), IUGR was present in 12/31 cases (38.7%), IUFD in 14/21 cases (45%).

Oligohydraminos 8/143 (5.4%) is the second common noninfectious risk factor. Our findings correlate to the study performed by Krishna Jagatia et al (2013)⁵

Table: Comparative Study in Oligohydraminos

	Krishna Jagatia	Present Study	
	et al (2013)		
Mean maternal age	23.66 years	26.8years	
Mean birth weight	2.33kg	1.4kg	
Nicu admission	22%	25%	
IUGR(SMA)	18%	37%	
IUFD (No.of cases)	4	2	

The mean birth weight is 1.4 kg the perinatal outcome was poor with 37% cases showing IUGR

and 25% showing required NICU admission. 2/8 (25%) cases showed perinatal death.

Our histopathological findings correlate with the study performed by Hemlata et al $(2015)^{6}$.

Table: Comparitive Study of Placental Lesions inOligohydraminos

	Hemlata et al (2015).	Present study
Amniotic Nodosum	61%	50%
Infarcts	92%	25%
Syncytial knots	84%	75%
Deciduitis	-	50%
Chorioamnionitis	-	50%

Diabetes was present in 5/143 cases (3.49%).All the mothers showed increased blood sugar levels. Mean birth weight is 2606 g. The foetus born to the diabetic mothers showed NICU admission in 1/5 cases (20%), preterm birth in 3/5 cases (60%) and IUFD in 1/5 cases (20%).

The study of placenta revealed changes that correlate to the study performed by Tiwari et al $(2011)^7$

Tiwari et al	Present study
(2011)	
80%	100%
100%	60%
100%	60%
80%	20%
-	40%
	(2011) 80% 100% 100%

Tiwari et al (2011) showed thickened basement membrane and perivillous fibrin in 100% cases as compared to our study which is 60%. In our study chorangiosis was also present in 40% cases.

6/143 (4.2%) cases presented with antepartum haemorrhage (APH). IUFD was present in (50%) cases. IUGR, preterm in (16%). (33%) showed admission to NICU. Microscopic lesions in the placenta were increased syncytial knots and deciduitis in (50%). Infarct, perivillous fibrin, fibrinoid necrosis, chorioamnionitis and funisitis in (16%) cases.

5/143 (3.5%) cases presented with PROM. Deciduitis was seen in (80%) cases, chorioamn-

ionits in (60%), calcification and perivillous fibrin in (40%).

2/143 mothers presented with bad obstetric history. Thickened basement membrane, villitis, deciduitis, infarct, fibrinoid necrosis, chorangiosis were present in (50%) cases.

The infectious causes observed were hepatitis HEV infections 6/143 (4.2%), HbsAg 2/143 (1.39%), HIV 4/143 (2.79) also one case of varicella infection is observed 1/143 (0.69%) and one case of VDRL positive 1/143 (0.69%).

HEV infected mothers in our study showed preterm birth in 2/6 (33%), IUGR in 2/6 (33%) and IUFD in 1/6 (16%). This is similar to the study performed by Kumar et al. (2004)⁸ which showed mortality in (26.9%).

Histologically all the cases in our study infected with HEV showed villitis 6/6 (100%), deiciditis 3/6 (50%) and chorioamnionitis 6/6 cases(100%).

Hbsag positive mothers were (1.39%). All the foetus were born preterm. Chorioamnionitis present in (100%) cases. Chorangiosis, perivillous fibrin, and funisitis in (50%) cases.

We have encountered 4/143 (2.72%) cases of HIV positive mothers. Mean foetal birth weight in these cases is 1525 g. The perinatal outcome was poor,1/4 cases shows IUFD (25%), 2/4 cases showed IUGR (50%),1/4cases showed preterm birth (25%).

Microscopic lesions were compared with that of Ackerman et al $(2013)^{9}$

	Ackerman et al	Present study
	(2013)	
Chorioamnionitis	27%	100%
Deciduitis	21%	75%
Perivillous fibrin	-	50%
Calcification	-	25%
Villitis	1	-

Table No 19: Comparative Studies in HIV

The percentage of chorioamnionitis and deciduitis is higher in our study than Ackerman et al. In our study we have also diagnosed one case of CMV deciduitis.

One case of maternal varicella infection was observed with IUGR and NICU admission.

Microscopically inflammation of the membrane and deciduas was present.

One VDRL positive was also encountered with preterm delivery. Microscopically chorioamnionitis was observed.

The most common non-infectious risk factor encountered was fever 20/143 (13.9%). No any specific aetiology was diagnosed by the obstetrician and the mothers presented with fever only.

Gross examination of the placenta didn't reveal any significant pathology. Microscopic examination revealed increased syncytial knots in 5/20 cases (25%). Deciduitis was present in 17/20 cases (85%), increased perivillous fibrin 7/20 cases (35%), calcification 7/20 cases (35%), fibrinoid necrosis 5/20 (25%). Infarct and villitis was present in 1/20 cases (5%), chorioamnionitis is present in 9/20 (45%).

The cases showed poor perinatal outcome with IUGR in 8/21cases (38%), 3/21 preterm delivery in (14%), and IUFD in 2/21 cases(9.5%), Postterm delivery in 2/21 cases (9.5%) and NICU admission in 7/21 (33.3%).

In the study performed by $Altshuler^{10}$ chorangiosis was seen in (5%) cases while in our study it is slightly higher (6.16%).

We have also encountered one case of chorangioma 1/146(0.68%), the foetus was full term with no any other abnormality.

The most common lesion in membranes was chorioamnionitis 58/146 (40%), meconium stained liquor and amniotic nodosm 4/146 (2.7%) each.

The lesions associated with umbilical cord were funisitis 13/146 cases (8.09%). We have also encountered cases of single umbilical artery 2/146 ((1.36%).This figure was slightly higher than Leung et al ¹¹ who reported single umbilical artery in (0.28%).

1/2 cases (50%) associated with poor foetal outcome i.e IUFD and congenital anomaly which is slightly higher than Leung et al i.e. (44.7%).

In our study poor perinatal outcome were present in 110/143 cases (76.9%).IUGR being the most common i.e 39/143 cases (27.3%) followed by IUFD 30/143 (20.9%), preterm delivery 23/143 (16%),babies born with congenital anomaly 6/143 (4.2%), twin pregnancy 7/143 (4.9%), post term pregnancy 4/143 (2.79%), triplet pregnancy 1/143 (0.7%).

IUGR was the most common perinatal outcome observed in our studies. Mean foetal weight was 928 g in IUGR group .NICU admission was seen in 19/39 (48.7%) cases.

The placental weight reduced to 185 g in IUGR cases as compared to mean placental weight of 513 g in normal group.

Microscopic lesions observed in IUGR cases were increased syncytial knots (66%) infarcts (12%), perivillous fibrin (35.89%), fibrinoid necrosis of the villi (17%) cytotrophoblastic hyperplasia (10.2%), thickened basement membrane (7.69%) and calcification (35.89%). The findings were compared with the studies done by Shirishkar et al $(2014)^{12}$ and S .Kotgirwar et al (2011)¹³

	Shirishkaret al (2014)	S Kotgirwar et al (2011)	Present study
Mean placental weight	400g in term pregnancy and reduced in IUGR	281 g in IUGR	185 g in IUGR
Mean foetal weight	-	1508 g in IUGR	928 g in IUGR
Syncytial knots	24%	60% increased	64% increased
Infarcts	68%	1.8%	12%
Perivillous fibrin	13%	16.7%	35.8%
Calcification	53%	60%	35.8%
Fibrinoid necrosis	8%	46.7%	17%
Cytotrophoblastic hyperplasia	18%	-	10.2%
Thick basement membrane	34%	-	7.69%
PIH risk factor	23%	-	30%

 Table No 20: Comparative Studies in IUGR

Shilpa Jawahar Patil et al JMSCR Volume 06 Issue 09 September 2018

In contrast to the two studies where they didn't find any lesion associated with membrane or cord in our study .Deciduitis was present in 25/39 cases (64.10%), chorioamnionitis was present in 20/39 cases (51.2%) and funisitis in 4/39 cases (10.25%), villitis was present in 2/39 cases (5.1%)The most common risk factor in our study causing IUGR was maternal hypertension 12/39 cases (30%). This finding in Shirishkar et al (2014) where PIH was the cause for IUGR in (23 %) cases and study done by Yucesoy G et al (2005) ¹⁴which showed with (54.11%)severe preeclampsia and (34.5%) with mild preeclampsia cause IUGR in (29.4%). The other risk associated with IUGR were maternal fever 8/39 cases (20.5%), oligohydraminos 3/39 cases (7.6%), PROM 1/39 cases (2.56%).HIV infection 2/39 cases (5.12%) and HEV 2/39 cases (5.12%).

The second poor perinatal outcome studied was IUFD and still births. We have analysed the risk factors, placental pathology and its relation to the outcome. The risk factors were compared to the study performed by Sharma, et al (2016)¹⁵

Table No 21: Comparative Studies of RiskFactors in IUFD and Still Births

	Sharma, et al	Present
	(2016)	Study
Maternal Hypertension	32.8%	46.6%
APH	18.8%	10%
Congenital malformation	8.8%	10%
Diabetes	2.4%	3.3%
Fever	2.4%	6.6%
Infective hepatitis	0.8%	3.3%

The mean birth weight in our study caused by IUFD is 676 g and 4/30 cases showed NICU admission.

The placental examination revealed reduced mean placental weight i.e 306 g. Infarcts were present in 14/30 cases (46.6%) and 6/30 (20%) cases showed retroplacental hematoma.

The histological lesions were compared with the study performed by Gunyeli et al $(2011)^{16}$

Table No 22: Comparative Studies of Histology
of Placenta in IUFD and Still Births

	Gunyeli et	Present
	al (2011)	Study
Infarction	36%	36.6%
Villitis	37%	10%
Fibrinoid Necrosis of Villi	31%	30%
Perivillous Fibrin	31%	30%
Calcification	-	6.6%

Our study showed one case of single umbilical artery associated with IUFD (3.3%) which is less as compared to the study done by Burshtein et al (2011) where the incidence was $(6.6\%)^{17}$

The other common poor perinatal outcome present in our study was preterm deliveries 23/143 (15.75%). 3/23 cases showed NICU admission (13%).

Histology showed inflammation of decidua in 8/23 cases (34%), chorioamnionitis in 12/23 (52%) and funisitis in 4/23 cases (17.39%), villitis in 2/23 cases (8.7%). This percentage of inflammatory lesions causing preterm birth in our study was higher as compared to the study done by Vedovato S et al (2010) ¹⁸ where the percentage of associated inflammation was 30%.

The study done by Z. Liu et al $(2013)^{19}$ revealed inflammatory lesions in preterm birth as (48%), of which chorioamnionitis contribute (40-70%).

The other histological lesion seen were perivillous fibrin 9/23 cases (39%), increased syncytial knots 10/23 cases (43%), chorangiosis 6/23 cases (26%). In our study 7 (4.9%) cases presented with twin gestation.1 out of 7 cases showed placenta with two disc while others were with single disc. All were monochorionic diamniotic. Increased syncytial knots present in (71%), calcification in (42%), chorangiosis in (28%), perivillous fibrin in (14%). The mean birth weight was 1510 g and (85%) were admitted in NICU. IUGR was present in (57%) and preterm birth were in (42%).

One case of triplet pregnancy was studied. Three discs were present on gross. Microscopy showed increased syncytial knots, perivillous fibrin. All the three foetus were born preterm.

The babies born with congenital anomalies are 6/143 (4.0%). The cases showed IUFD in 3/6

cases (50%) which is higher than study done by Sharma et al¹⁵ where the percentage was (8.8%). There was single umbilical artery in one case.

Histology revealed perivillous fibrin in 3/6 (50%) cases, increased syncytial knots 4/6 (66%) cases, calcification 2/6 cases (33%), deciduitis and chorioamnionitis in1/6 cases (16%).

Post term delivery were present in 4/143 cases (2.79%). Histology showed deciduitis in 2/4 (50%) cases, increased syncytial knots and thick basement membrane, fibrinoid necrosis, and calcification in 1/4 cases (25%) Chorioamnionitis in 2/4 cases (50%).

Conclusion

A two year prospective study was done in the department of pathology of tertiary care hospital. A total of 146 placentas were studied.

- 72% of the mothers were in the age group of 21-30 yr. The youngest was of age 18 yrs and the oldest was 36 yrs. None of the female was above 40 yrs and below 15 yrs of age.
- Most common pregnancy related risk factor was hypertension in pregnancy (21.08%) and was associated poor peinatal outcome.
- Most common general risk factor observed was maternal fever (13.9 %).
- Various histological lesions were observed in our study. Most common histological lesion observed was chorioamnionitis (41.95%) followed by deciduitis (41.25%)
- Overall poor perinatal outcome was present in 110 out of 143 (76.02%).
- ➤ The commonest poor perinatal outcome observed was IUGR 39 out of 143 (27.2%).
- In IUGR the most common risk factor observed was PIH 12 out of 39 (30.76%). The commonest placental lesion observed was deciduitis 25 out of 39 (64.10%) and chorioamnionitis 20 out of 39 (51.2%), calcification and perivillous fibrin were present in 14 out of 143 cases (35.9%) each.

- IUFD and still births were present in 30 out of 143 cases (20.97 %).The most common risk factor associated was PIH 14 out of 30 cases (46.6%).The histological lesions in descending order of frequency were Chorioamnionitis 17 out of 30 cases (56.6%), infarct 11 out of 30 cases (36.6%), deciduitis 10 out of 30 cases (33.3%), fibrinoid necrosis 9 out of 30 cases (30%), funisitis 7 out of 3(23.3%)
- Congenital anomalies in the baby were present in 6 out of 143 cases (4.19%). Histology of the placenta in these cases revealed perivillous fibrin in 3 out of 6 (50%) cases, calcification 2 out of 6 cases (33%), deciduitis and chorioamnionitis in1 out of 6 cases (16%).
- Preterm births were 23 out of 143 cases (15.7%). Histology in these cases revealed chorioamnionitis in 12 out of 23 (52%), deciduitis in 8 out of 23 cases (34%) and funisitis in 4 out of 23 cases (17.39%) Inflammation of membrane, cord and decidua were responsible for uteroplacental insufficiency and poor pregnancy outcome. Examination of placenta is essential for the histological diagnosis of the lesions. It also helps in diagnosis of the disease which may not be suspected by the obstetrician.

Acknowledgements

Department of Gynaecology, Sir J J Hospital All maternity Patients Department of pathology, Sir J J Hospital

Funding: None Competing Interests: None

Reference

 Sills A, Steigman C, Ounpraseuth ST, Odibo I, Sandlin AT, Magann EF. Pathologic examination of the placenta: Recommended versus observed practice in a university hospital. Int J Womens Health. 2013;5(1):309–12.

- Gude NM, Roberts CT, Kalionis B, King RG. Growth and function of the normal human placenta. Thromb Res [Internet].
 2004 Jan 1 [cited 2016 Dec 18];114(5– 6):397–407. Available from: http://www.thrombosisresearch.com/article /S0049384804003421/fulltext
- Majumdar S, Dasgupta H, Bhattacharya K, Bhattacharya a. A Study of Placenta In Normal and Hypertensive Pregnancies. J Anat Soc India. 2005;54(2):1–9.
- Kurdukar MD, Deshpande NM, Shete SS, Zawar MP. Placenta in PIH. Indian J Pathol Microbiol [Internet]. 2007 Jul [cited 2016 Dec 18];50(3):493–7. Available from:

http://www.ncbi.nlm.nih.gov/pubmed/178 83116

 Jagatia K, Singh N, Patel S. Maternal and fetal outcome in oligohydramnios- Study of 100 cases. Int J MedSci Public Heal [Internet]. 2013;2(3):724–7. Available from:

http://www.scopemed.org/?mno=35844

- D. Hemalatha Devi, N. Uma. Prospective Study of Correlation between Perinatal Outcome and Histopathology of Placenta in Cases of Oligohydramnios. Journal of Evidence based Medicine and Healthcare; Volume 2, Issue 5, February 02, 2015; Page: 493-504.
- Tewari V, Tewari A, Bhardwaj N. Histological and histochemical changes in placenta of diabetic pregnant females and its comparision with normal placenta. Asian Pacific J Trop Dis. 2011;1(1):1–4.
- Kumar A, Beniwal M, Kar P, Sharma JB, Murthy NS. Hepatitis E in pregnancy. Int J Gynecol Obstet [Internet]. 2004 Jun [cited 2016 Dec 18];85(3):240–4. Available from: http://www.ncbi.nlm.nih.gov/pubmed/151 45258
- 9. Ackerman IV W, J. Kwiek J. Role of the Placenta in Adverse Perinatal Outcomes

among HIV-1 Seropositive Women. J Nippon Med Sch [Internet]. 2013 [cited 2016 Dec 19];80(2):90–4. Available from: http://jlc.jst.go.jp/ DN/JST . JSTAGE/jnms/80.90?lang=en&from=Cros sRef&type=abstract

- 10. Altshuler G. Chorangiosis. An important placental sign of neonatal morbidity and mortality. Arch Pathol Lab Med [Internet]. 1984 Jan [cited 2016 Dec 18];108(1):71–4. Available from: http://www.ncbi.nlm.nih.gov/pubmed/654 6343
- 11. AK Leung et alSingle Umbilical Artery. A Report of 159 Cases.Am J Dis Child 143 (1), 108-111. 1 1989.
- Shirishkar .V., Patole.K.Study of Placental Insufficiencies in IUGR Babies in Term Pregnancies.MVP Journal of Medical Sciences, July 2014 Vol 1(2), 80–83.
- 13. Kotgirwar S, Ambiye M, Athavale S, Gupta V, Trivedi S. Study of gross and histological features of placenta in intrauterine growth retardation. J Anat Soc India. 2011;60(1):37–40.
- 14. Yucesoy G, Ozkan S, Bodur H, Tan T, Calişkan E, Vural B, Corakçi A.Maternal and perinatal outcome in pregnancies complicated with hypertensive disorder of pregnancy: a seven year experience of a tertiary care center. Arch Gynecol Obstet. 2005 Nov;273(1):43-9.
- 15. Sharma S, Sidhu H, Kaur S. Analytical study of intrauterine fetal death cases and associated maternal conditions. Int J Appl basic Med Res [Internet]. 2016;6(1):11–3. Available from: http://www.ncbi.nlm.nih.gov/ pubmed/ 26958515%5Cnhttp://www.pubmedcentral .nih.gov/articlerender.fcgi?artid=PMC476 5266
- 16. Günyeli I, Erdemoğlu E, Ceylaner S, Zergeroğlu S, Mungan T. Histopathological analysis of the placental lesions in pregnancies complicated with IUGR and

stillbirths in comparison with noncomplicated pregnancies. J Turkish Ger Gynecol Assoc [Internet]. 2011;12 (2):75–9. Available from: http://www.pubmedcentral.nih.gov/articler ender.fcgi?artid=3939110&tool=pmcentre z&rendertype=abstract

- 17. Burshtein S, Levy A, Holcberg G, Zlotnik A, Sheiner E. Is single umbilical artery an independent risk factor for perinatal mortality? Arch Gynecol Obstet [Internet].
 2011 Feb 19 [cited 2016 Dec 18];283(2): 191–4. Available from: http://link.springer.com/10.1007/s00404-009-1326-3
- Vedovato S, Zanardo V. [Chorioamnionitis and inflammatory disease in the premature newborn infant]. Minerva Pediatr [Internet]. 2010 Jun [cited 2016 Dec 18];62(3 Suppl 1):155–6. Available from: http://www.ncbi.nlm.nih.gov/ pubmed /21090086
- 19. Liu Z, Tang Z, Li J, Yang Y. Effects of placental inflammation on neonatal outcome in preterm infants. Pediatr Neonatol [Internet]. 2014;55(1):35–40. Available from: http://dx.doi.org/10.1016/j.pedneo.2013.05 .007.