www.jmscr.igmpublication.org Impact Factor (SJIF): 6.379

Index Copernicus Value: 71.58

ISSN (e)-2347-176x ISSN (p) 2455-0450

crossrefDOI: https://dx.doi.org/10.18535/jmscr/v6i7.80

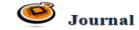

### Journal Of Medical Science And Clinical Research

An Official Publication Of IGM Publication

#### **Case Report**

## Multi Organ Echinococcosis Including Liver, Lung, and Breast: A Rare Case Report

Authors

# Dr Nafees Ahmad Khan, Dr Salauddin, Prof. Mohammad Shameem, Dr Ashish Jain, Dr Arshad Ejazi, Dr Arif, Dr Shahzad

Department of Pulmonary Medicine, J.N. Medical College, AMU Aligarh Department of Pulmonary Medicine, Max super-speciality Hospital, Saket, New Delhi Corresponding Author

#### **Dr Nafees Ahmad Khan**

Assistant Professor, Dept of Pulmonary Medicine, J.N. Medical College, AMU Aligarh U.P. India 202002 Email: *Nafees.doc@gmail.com*, Phone - +91-8587052608

#### **Abstract**

Hydatid disease (HD) is endemic in the many part of the world with more prominent regions are South America, New Zealand, Australia, Middle East Africa, Turkey and Southern Europe, but small foci are common in almost every region of the world including India where the prevalence of Hydatid cyst high in Tamil Nadu, Andhra Pradesh, and Jammu and Kashmir. Infestation by Echinococcus granulosus in humans most commonly occurs in the liver (55-70%) followed by the lung (18-35%); the two organs can be affected simultaneously in about 5-13% of cases. Incidence of unusual sites is about 8-10%. It is not very common to find multi-organ involvement of hydatid cyst. We present a case of a 23-year-old Female with multi-organ echinococcosis with extensive pulmonary and hepatic involvement including breast.

Keywords: Hydatid cyst, multi-organ involvement, lung, liver.

#### Introduction

Hydatid disease is caused by larvae of the tapeworm Echinococcus. Four species are recognized and the vast majority of infestations in humans are caused by E. granulosus. E. granulosus causes cystic echinococcosis, which has a worldwide distribution. The most common organ involvement is liver followed by Lung. Incidence of HD involving the spleen, kidney, peritoneal cavity, skin and muscles is about 2% each and incidence of the heart, brain, ovaries, pancreas, gallbladder, vertebral column, breast, and bones thyroid gland, involvement is about 1%

each<sup>[1]</sup>. Multi-organ abdominal HD is the most serious form of HD and is potentially fatal.

#### Case report

This was a 23 year old female patient presented to us with the c/o cough and right hycondrial pain for 1 months which was not relived with cough syrup and pain killers. A chest X-ray done show multiple rounded opacity in B/L lung field. At the time of presentation she was having pain in Rt hypocondrium and cough. The examination at admission showed pulse, 120/min; respiration-20/min, blood pressure-100/64 mmHg, afebrile on

## JMSCR Vol||06||Issue||07||Page 463-465||July

touch, she was conscious and well oriented. There was no palpable superficial lymph nodes, no generalized edema, normal breath sound. abdomen was soft and flat, and there was some tenderness in right upper quardrent but no rebound tenderness or rigidity. Her routine blood investigation was normal including complete blood count, normal eosinophils, renal functions and liver functions. She was advised to do a chest X ray (Fig-1) which showed multiple cystic lesion in bilateral lung field. MRCP (Fig-2) was also done which showed multiple cystic lesion in liver with few of them showing hydatid memberane within it. Her serum ecchinococcus IgG (EIA) was >200 u/ml. (normal is <8). In v/o very high IgG level and characteristic radiological findings she was diagnosed as hydatid cyst of the lung, liver and Left breast and she was started on albendazole.

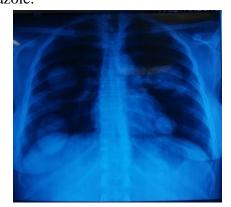

Fig 01

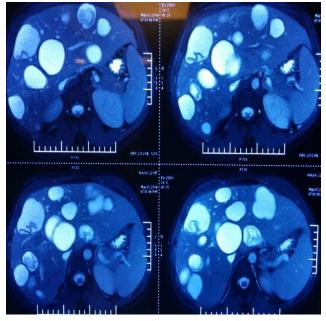

Fig 02

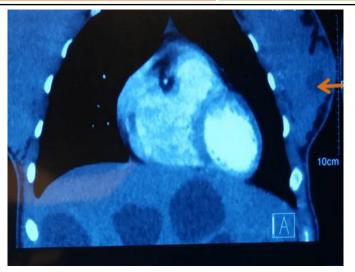

Fig 03

#### Discussion

Hippocrates was first to illustrate a liver hydatid cyst. Hydatid disease is endemic cattle farming areas of Asia, North and East Africa, South America, Australia, and the Middle East<sup>1</sup>. Dogs and other carnivorous animals are definitive hosts, while sheep, cattle, horses, and goats are intermediate hosts. Humans are an accidental and dead-end intermediate host<sup>2,3</sup>. Clinical presentation depends upon the size, site, and depth of the lesion. Unless these slowly enlarging cysts express space occupying effects on specific organs, patient usually remain asymptomatic. Pulmonary symptoms include cough, chest painand haemoptysis, while hepatic involvement may cause fever, right upper quadrant pain, urticaria, eosinophilia. pruritis, or Other presentations may include anaphylaxis, pathological fractures (bone involvement), neurological deficit (CNS involvement), pericarditis, arrhythmias (CVS involvement) and pelvic masses<sup>4</sup>. Radiographic imaging studies are important detecting and evaluating echinococcal cysts. Plain films will reveal unruptured pulmonary cysts as rounded masses of uniform density while ruptured cysts result in complex cavitary lesions with variable radiographic features, which include an air-fluid level, a floating membrane (water-lily sign), a double wall, an essentially dry cyst with crumpled membranes (serpent sign, rising sun sign) or an

## JMSCR Vol||06||Issue||07||Page 463-465||July

empty cyst<sup>5</sup>. The most useful diagnostic utility is ultrasound or CT, on which lesions appear well defined, with or without internal separation<sup>6,7</sup> .Treatment modalities include medical therapy percutaneous with albendazole, aspiration, infusion of scolicidal agents and re-aspiration of cyst content (PAIR) and surgical resection. Treatment is based on considerations of the size, distribution, location and manifestations of the cysts, as well as the overall health of the patient<sup>8</sup>. This patient had disseminated i.e. pulmonary and abdominal echinococcosis so 400 mg of oral daily started. albendazole twice echinococcosis is mainly prevalent in rural areas, patients present at all levels of health care owing to complications of the diseaseor the lack of a definitive diagnosis. Various radiological modalities are used in the diagnosis, treatment and follow-up of echinococcosis. Involvement of breast is extremely rare in hydatid cyst. But in our case there was a small hydatid cyst in left breast (Figure-3). Prompt recognition of the radiological features may prevent serious life threatening complications, which makes the radiologist an important role-player in the management of these patients.

#### References

- McManus DP, Zhang W, Li J, Bartley PB. Echinococcosis. Lancet. 2003;362:1295–304. [PubMed]
- Goel MM, Verma N, Sagar M. Disseminated intra-abdominal hydatidosis causing acute intestinal obstruction-a rare presentation. BMJ Case Rep. 2010:2010. [PMC free article] [PubMed]
- 3. Kumar S, Gautam S, Prakash R, Kumar S, Srivastava VK. Simultaneous primary hydatid cysts of liver and spleen with spontaneous intraperitoneal rupture of liver cyst. J ClinDiagn Res. 2014;8: NJ01.[PMC free article] [PubMed]
- 4. Grainger RG, Allison D, Adam A, Dixon AK. Diagnostic Radiology. 4th ed. New

- York: Churchill Livingstone, 2001: 400-401.
- 5. Dahnert W. Radiology Review Manual. 6th ed. Philadelphia: Lippincott Williams & Wilkins, 2007: 500-501.
- 6. Symeonidis N, Pavlidis T, Baltatzis M, Ballas K, Psarras K, Marakis G, Sakantamis A. Complicated liver echinococcosis: 30 years of experience from an endemic area. Scand J Surg. 2013;102:171–177. [PubMed]
- 7. Mastrandrea S, Stegel G, Piseddu T, Ledda S, Masala G. A retrospective study on burden of human echinococcosis based on Hospital Discharge Records from 2001 to 2009 in Sardinia, Italy. Acta Trop.2012;123:184–189. [PubMed]
- 8. Hahm MH, Kim HJ, Shin KM, Cho SH, Park JY, Jung JH, Jeong JY, Bae JH. Concurrent invasive ductal carcinoma of the breast and malignant follicular lymphoma, initially suspected to be metastatic breast cancer: a case report. J Breast Cancer. 2014;17:91–97. [PMC free article] [PubMed].