www.jmscr.igmpublication.org Impact Factor (SJIF): 6.379

Index Copernicus Value: 71.58

ISSN (e)-2347-176x ISSN (p) 2455-0450

crossrefDOI: https://dx.doi.org/10.18535/jmscr/v6i7.100



Mandibular Condylar Hyperplasia: Diagnosis and ManagementAuthors

Dr Prakhar Katta¹, Dr Raghav Mehta², Dr Vikas Singh³, Dr Ruchika Tiwari⁴ Dr Gaurang Thanvi⁵, Dr Shivani Sharma⁶

^{1,2}IIIrd Year PG Department of Oral & Maxillofacial Surgery Mahatma Gandhi Dental College, Jaipur Rajasthan

^{3,4}Professor Department of Oral & Maxillofacial Surgery Mahatma Gandhi Dental College, Jaipur Rajasthan ⁵IInd Year PG Department of Oral & Maxillofacial Surgery Mahatma Gandhi Dental College Jaipur Rajasthan

⁶IInd Year PG Department of Oral & Maxillofacial Surgery Mahatma Gandhi Dental College, Jaipur Rajasthan India

Abstract

Background and Objectives: Excessive growth of mandibular ramus, condyle and body elicits facial asymmetry is named-Mandibular condylar hyperplasia. Its therapeutic management is not a consensus and, due to its complexity, is a challenge for orthodontists and maxillofacial surgeons. This study focus at discussing the diagnostic, clinical and therapeutic aspects of the management of this disease, with explanation of condylectomy procedure.

Case Report: A Male patient of 22 years old, had a complain of facial asymmetry and pain on left temporomandibular joint. Patient had no relevant medical or family history of such deformity and had no history of trauma to joint or infection.

This was a case of hemimandibular elongation which was treated with condylectomy.

Conclusion: Condylectomy is an effective procedure approach, for reducing the excess bony mass and also has no such complications of joint functioning post operatively. This prevents progress of dento-facial deformity and minimize its psycological impact.

Keywords: Temporomandibular joint disorders, Facial asymmetry, Hyperplasia, Mandibular condyle.

Introduction

Introduction of Mandibular condylar hyperplasia was first done by Robert Adams in 1836, when he was describing a case of rheumatoid arthritis¹. It is a pathology of temporomandibular joint (TMJ) where there is an excessive growth of mandible occurs, commonly it occurs unilaterally, which leads to unpleasing and asymmetric aesthetics as well as and functional problems². It's incidence ranges between 10 and 30 years of age, although there are cases who reported the incidence of 9 to

80 years of age, and this occurrence of discrepancy is due to patient's willingness to consult a surgeon for treatment ^{3,4}. It has unknown etiology, however some factors have been reported, like hyper-remodelling of condyle after trauma, joint infection, hormonal disorders, mandibular condyle hyper vascularisation, genetic factors and intrauterine changes⁵. Obwegeser and Madek in 1986 have given the classification of mandibular condylar hyperplasia under heading: hemimandibular elongation and hemimandibular

JMSCR Vol||06||Issue||07||Page 580-584||July

hyperplasia. However, the disease may diagnose as hybrid unilateral or combined bilateral⁶. In case of hemimandibular elongation, growth vector has ipsilateral deviation. In case of mandibular condylar hyperactivity in a post-puberty phase, there might be ipsilateral posterior open bite due to lack of maxillary compensation⁷.In functional aspect, mandibular condylar hyperplasia affects phonetic, chewing and swallowing ability due to occlusal disharmony, nasal obstruction due to deviation of nasal septum and turbinates hypertrophy^{7,8}. Diagnosis is made clinically and by images². Approximately 98% of facial growth is complete between 17 and 18 years of age in males and 15 years of age in females. During growth phase, mandible grows from Condylion (most posterio-superior point of mandibular condyle) to Point B (point located in the largest concavity of the chin symphysis anterior face) at a speed of 1.6mm/year in females and 2.2mm/year in males therefore accelerated growth of mandible indicate active mandibular may condyle hyperplasia⁸. Positrons emission tomography (PET) is coming as a new advancement to study

such disease¹⁰. Treatment depends on activity of mandibular condyle (active versus non active hyperplasia), malocclusion, on the level of asymmetry and age¹¹. Different therapeutic possibilities have been described yet from condylectomy^{12,13} to orthognatic surgery, with or without associated orthodontics²but have complications and undesirable result more as compare to treatment done in this case.

This report aimed at diagnostic process and treatment, clarifying the role of condylectomy as increasingly used technique, by presentation of a case report. Major signs are contralateral deviation of the chin and of the lower dental midline, ipsilateral molar relationship Class III and contralateral crossbite. On the other hand, hemimandibular hyperplasia is shows tridimensional growth of the affected side, with vertical increase of the lower hemi-third of the face and infero medial projection of mandibular basilar edge. In general, there is minimum deviation of the chin, maxillary occlusal plane inclination and shifted lower dental midline.

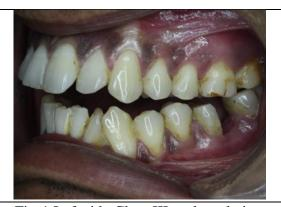

Fig-1 Left side Class III molar relation

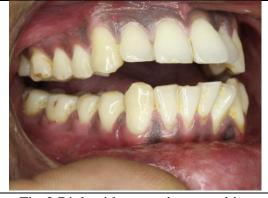

Fig-2 Right side posterior cross bite

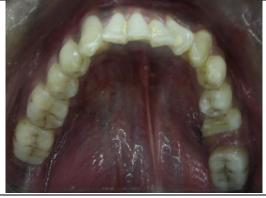

Fig-3 Deviation of midline

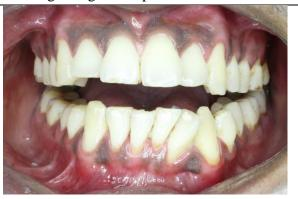

Fig-4 Maxillary inclination

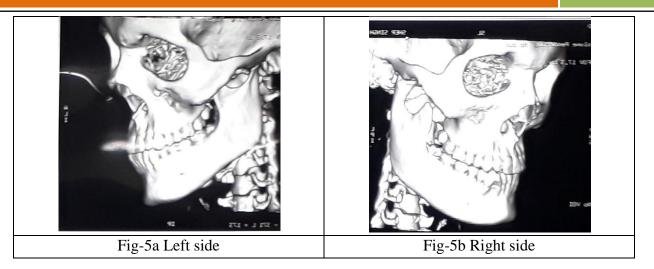

Case Report

A Male patient of age 22 years old, complain of facial asymmetry and pain temporomandibular joint. Patient had no relevant medical or family history of facial deformity, no history of previous trauma to joint or infection. Clinically molar relationship is Class III to the left(Fig-1), right posterior crossbite (Fig-2) and inferior dental midline deviation less than 4mm to the right(Fig-3) and minimal inclination of maxillary occlusal plane to the left (Fig-4).. CT scan with 3D reconstruction confirms hyperplasia of left side(Fig-5a and b). Mouth opening was 40mm, with 7mm of lateral movement to the right of illustrate the Muscle and joint has pain on palpation of affected side worsened by chewing.

Diagnosis made was active mandibular condylar hyperplasia of hemimandibular elongation type. Treatment plan was made of low condylectomy to the left with removal of superior mandibular condyle was explained to patient. Surgical technique include pre auricular Thoma's angulated incision and exposing site (Fig-6). Then, osteotomy was performed with removal of condyle fragment (Fig-7) washing of the cavity with saline and closure was done with vicryl 3-0, ending with ethilion 4-0 (Fig-8). In the immediate postoperative period, liquid and soft diet was instructed for 3- 4 weeks. An appreciable facial symmetry achieved post operatively as compare to pre-op (Fig-9). Functional joint exercises was instituted¹⁵ to recover lateral and vertical

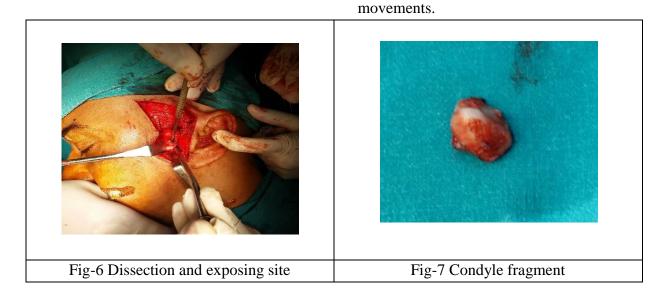

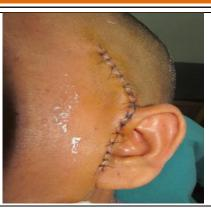

Fig-8 Closure of site

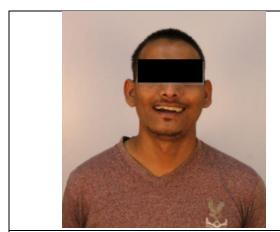

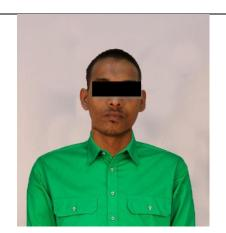

Fig-9 Pre-op and Post-op

Discussion

When mandibular condylar hyperplasia is suspected, clinical as well as radio graphical evaluation shall include documentation with, study models, extra and intraoral photographs and some imaging exams, such as panoramic and face profile. Mandibular condyle growth can also be evaluated by means of skeleton bone scintigraphy¹².

Condylectomy is currently considered a safe and effective surgery to eliminate mandibular condylar growth centre which is hyperactive^{9,14}. Performing in early ages^{4,14,15} before the end of growth is more beneficial and reduce the complexity of case. Mandibular hypercorrection with orthogenetic surgery is not recommended, because its results are unpredictable⁸. Condylectomy aims at removing joint cartilage responsible for active growth¹². This cartilage is considered a centre of craniofacial growth. In a normal mandibular condyle this growth is complete at approximately 20 years of age

In the lack of scientific evidence to support an ideal condylectomy depth, this varies from mandibular condyle osteoplasty (2-3mm)¹²⁻¹⁷, to high condylectomy (4-5mm)^{2,9,14,17,18,19} to low condylectomy (8-12mm)^{13,16,20}. High condylectomy allows the removal of cartilaginous surface and subcondral bone, eliminating growth center². We favour condylectomy since it has more predictable results.

Conclusion

Treatment of mandibular condylar hyperplasia is still controversial. Condylectomy is considered a safest, effective and essential surgery to prevent exaggerated growth of condyle.

References

- 1. Rushton MA. Unilateral hyperplasia of the mandibular condyle. Proc R Soc Med. 1946;39(7):431-8.
- 2. Villanueva-Alcojol L, Monje F, Gonzalez-Garcia R. Hyperplasia of the mandibular

JMSCR Vol||06||Issue||07||Page 580-584||July

- condyle: clinical, histopathologic, and treatment considerations in a series of 36 patients. J Oral Maxillofac Surg. 2011;69(2):447-55.
- 3. Nitzan DW, Katsnelson A, Bermanis I, Brin I, Casap N. The clinical characteristics of condylar hyperplasia: experience with 61 patients. J Oral Maxillofac Surg. 2008;66(2):312-8.
- 4. Hampf G, Tasanen A, Nordling S. Surgery in mandibular condylar hyperplasia. J Maxillofac Surg. 1985;13(2):74-8.
- 5. Angiero F, Farronato G, Benedicenti S, Vinci R, Farronato D, Magistro S, et al. Mandibular condylar hyperplasia: clinical, histopathological, and treatment considerations. Cranio. 2009;27(1):24-32.
- 6. Obwegeser HL, Makek MS. Hemimandibular hyperplasia-hemimandibular elongation. J Maxillofac Surg. 1986;14(4):183-208.
- 7. Posnick JC. Asymmetric Mandibular Excess Growth Patterns. In: Duncan L, (editor). Orthognathic Surgery: Principles and Practice. Missouri: Elsevier; 2014. 807-65p.
- 8. Wolford LM. Morales-Ryan CA, García-Morales P, Perez D. Surgical management of mandibular condylar hyperplasia type 1. Proc (Bayl Univ Med Cent). 2009;22(4):321-9.
- Wolford LM, Mehra P, Reiche-Fischel O, Morales-Ryan CA, García-Morales P. Efficacy of high condylectomy for management of condylar hyperplasia. Am J Orthod Dentofacial Orthop. 2002;121(2):136-51.
- Laverick S, Bounds G, Wong WL. [18F]fluoride positron emission tomography for imaging condylar hyperplasia. Br J Oral Maxillofac Surg. 2009;47(3):196-9.
- 11. Alyamani A, Abuzinada S. Management of patients with condylar hyperplasia: a diverse experience with 18 patients. Ann Maxillofac Surg. 2012;2(1):17-23.
- 12. Monje-Gil F. Hiperplasia de cóndilo mandibular. In: Rafael Gómez, editor.

- Diagnóstico y tratamiento de la patología de la articulación temporomandibular: Madrid: Ripano; 2009. 611-35p.
- 13. Farina R, Pintor F, Perez J, Pantoja R, Berner D. Low condylectomy as the sole treatment for active condylar hyperplasia: facial, occlusal and skeletal changes. An observational study. Int J Oral Maxillofac Surg. 2015;44(2):217-25.
- 14. Brusati R, Pedrazzoli M, Colletti G. Functional results after condylectomy in active laterognathia. J Craniomaxillofac Surg. 2010;38(3):179-84.
- 15. Bertolini F, Bianchi B, De Riu G, Di Blasio A, Sesenna E. Hemimandibular hyperplasia treated by early high condylectomy: a case report. Int J Adult Orthodon Orthognath Surg. 2001;16(3): 227-34.
- 16. Farina R, Olate S, Raposo A, Araya I, Alister JP, Uribe F. High condylectomy versus proportional condylectomy: is secondary orthognathic surgery necessary? Int J Oral Maxillofac Surg. 2016;45(1):72-7.
- 17. Mehrotra D, Dhasmana S, Kamboj M, Gambhir G. Condylar hyperplasia and facial asymmetry: report of five cases. J Maxillofac Oral Surg. 2011;10(1):50-6.
- 18. Saridin CP, Gilijamse M, Kuik DJ, te Veldhuis EC, Tuinzing DB, Lobbezoo F, et al. Evaluation of temporomandibular function after high partial condylectomy because of unilateral condylar hyperactivity. J Oral Maxillofac Surg. 2010;68(5):1094-9.
- 19. Jones RH, Tier GA. Correction of facial asymmetry as a result of unilateral condylar hyperplasia. J Oral Maxillofac Surg. 2012;70(6):1413-25.
- 20. Delaire J. La place de la condylectomie dans le traitement des hypercondylies. Rev Stomatol Chir Maxillofac. 1983;84(1):11-8.