JMSCR Vol||05||Issue||08||Page 26118-26120||August

2017

www.jmscr.igmpublication.org Impact Factor 5.84 Index Copernicus Value: 83.27 ISSN (e)-2347-176x ISSN (p) 2455-0450 crossref DOI: _https://dx.doi.org/10.18535/jmscr/v5i8.23



Journal Of Medical Science And Clinical Research An Official Publication Of IGM Publication

Malakoplakia of Testis: A Rare Case Report

Authors **Dr Munireddy.M.V¹, Dr Bhaskaran.A², Dr Pavan.B.K³.** ¹Senior Resident, ²Professor, ³Assistant Professor Department of General Surgery, Sri Devraj Urs Medical College, Tamaka Kolar, India, 563101 Corresponding Author **Dr Munireddy.M.V** Adress: #1036/G, 1st Main, 2nd Cross, Geetanali Layout, Hal 3rd Stage, New Tippasandra, Bangalore Pin: 560075

Phone Number: 9900499533, Email: mreddydr@yahoo.co.in

Abstract

Malakoplakia is a benign condition described intialy in the urinary tract. Malakoplakia is an uncommon chronic inflammatory disease usually affecting the urogenital tract and often associated with the infection due to E. coli. It is characterised by the presence of Von Hansemann cells and intracytoplasmic inclusion bodies called Michaelis-Gutmann Bodies. The lesion mainly occurs in middle aged men, appearing clinically as epididymo-orchitis or testicular enlargement with fibrous consistency and some soft areas. Orchidectomy is the only way to differentiate the lesion from other malignant or infected processes. A 65 year old man presented with swelling of right testis since 3 months duration. There was a mild pain associated with swelling. There was no urinary disturbances to the patient. On examination, there was a swelling of right testis present. There was tenderness on palpation with preserved testicular senations. The swelling was firm in consistency. Ultrasound shown, the testicular mass with heterogeneous lesion with solid and irregular cystic ares. Patient underwent right inguinal orchidectomy. Histopathology of specimen shows the features of malakoplakia of testis. Patient treated with antibiotics and symptomatic medicatios. Follow up of patient for 2 years was asymptomatic.

Keywords: Michaelis gutmann bodies, Malakoplakia, Plakia, Histiocytes, Orchidectomy.

Introduction

Malakoplakia is a benign condition described intialy in the urinary tract, subsequently decribed in other organs like estis and epididymis. Malakoplakia is uncommon chronic an inflammatory disease usually affecting the urogenital tract and often associated with the infection due to E. $coli^{(1)}$. The condition was originally described by Michaelis and Gutmann in $1902^{(2)}$. The term malakoplakia was coined by Von Hansemann (from the Greek malakos, soft and *plakos*, plaque) in 1903⁽³⁾. Testes are affected in 12% cases. Malakoplakia is characterised by the presence of large cells with abundant, eosinophilic cytoplasm (von Hansemann cells). In their cytoplasm there are typical inclusions called Michaelis-Gutmann (MG) bodies. These range from 2 to 10, um in diameter and give a basophilic reaction with haematoxylin dye. Special stains reveal the presence of calcium and sometimes iron salts. Frequently MG bodies have a concentric laminated (targetoid or 'owl's eye') appearance. JMSCR Vol||05||Issue||08||Page 26118-26120||August

Case Report

A 65 year old man presented with swelling of right testis since 3 months duration. There was a mild pain associated with swelling. There was no urinary disturbances to the patient. On examination, there was a swelling of right testis present. There was tenderness on palpation with preserved testicular senations. The swelling was firm in consistency. The size of the swelling around 5x4 cms. There was enlarged inguinal lymph nodes. On investigations, there was rise in neutropil count with evidence of urinary infection examination. Ultrasound of urine of inguinoscrotal region revealed, heterogeneous lesion with solid and irregular thick walled cystic areas completely replacing riht testicle with increased vascularity in solid areas-right testicular neoplasm with denerative changes. Multiple testicular abscesses less likely. Patient treated symptomatically and was planned for surgery. underwent Patient right inguinal high orchidectomy. On table, the specimen was hard in consistency with few areas of cystic nature of specimen size12x5.5x4cm. The sent for hisopathology examination. External surface of specimen shows enalarged testis, of size 7x6x4 cm including epididymis. Cut surface shown solid with multiple cystic cavities filled with pus. Compressed testis is identifies at one end adjacent to the cavity. Microscopy of the specimen section studied shown destruction of normal parenchyma replaced by fibrocollagenous tissue infiltrated by inflammatory cells consisting of lymphocytes, plasma cells and large foamy histiocytes. These hystiocytes contain eosinophillic inclusions in their cytoplasm. These inclusions are PAS positive. These are michaelis gutmann bodies. These are all the features of malakoplakia. Final disgnosis of malakoplakia testis was made. Postoperatively patient improved well after treatment with antibiotics and symptomatic medications. Later patient discharged in stable condition. On follow up for 2 years patient was asymptomatic.

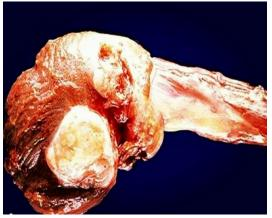

Figure 1: gross specimen testis

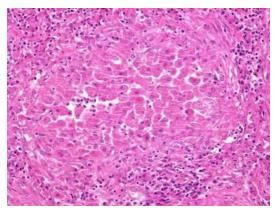

Figure 2: microscopy of testicular tumour

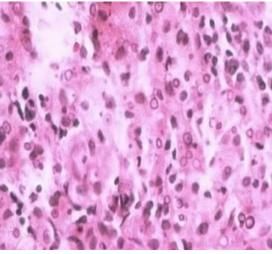

Figure 3: Michelis Guttmann bodies

Discussion

Testicular malakoplakia is a disease of adult man. For unknown reasons it originates right side three time ou of four⁽⁴⁾. Pain and swelling are usual symptoms, but painless enlargement may also be seen. Patients history usually revels urinary tract infection. The first case of testicular malakoplakia was published in 1958 by Haukohl and

JMSCR Vol||05||Issue||08||Page 26118-26120||August

Chinchinian⁽⁵⁾. The lesion occurs mainly in middle-aged men, appearing clinically as epididymo-orchitis affected in 12% cases. Several theories have been put forth, with three factors playing a major role: altered phagocytic function of macrophages, gram-negative infection and an abnormal immune $response^{(6)}$. Ineffective phagocytosis occurs due to defect in the lysosome response of macrophages to bacterial infections, usually by E. coli, as seen in our case. There seems to be an imbalance between cyclic adenosine monophosphate (AMPc) and cyclic guanosine monophosphate (GMPc), which causes inadequate lysosomic degranulation in the monocytes ⁽⁶⁾.

The association of coliform urinary infection with testicular malakoplakia can be explained by the fact that testicular infection may be acquired by retrograde spread from the urinary tract and is intratubular initially. The Sertoli cells and macrophages interact with bacteria, forming intracellular phagosomes which may fuse to form giant cytosegrosomes which undergo calcification resulting in MG bodies ⁽⁷⁾. Grossly the lesions are yellowish soft plaques as seen in our case or nodules. Microscopically Von Hansemann cells and intensely PAS-positive structures- MG bodies are pathognomonic of malacoplakia⁽⁷⁾. In a study

by McClure, out of the six cases in whom testicular tissue was taken and cultured for microorganisms, E. coli was cultured in four cases, Klebsiella pneumonia and Proteus species other cases⁽⁷⁾. Malakoplakia shoud in be differentiated from the testicular tuomurs which it grossly mimics, while very rarely histological appearance also can be mistaken for leydig cell tumours⁽⁸⁾. Orchidectomy is the only way to differentiate the lesion from other malignant or infectious processes like granulomatous orchitis. Although an infectious aetiology is evident, no antimicrobial therapy has been successful in the Fluoroquinolones, term. especially long ciprofloxacin, are the first choice drugs due to 80% to 90% effectiveness⁽⁶⁾. Patients with malakoplakia should be followed up periodically.

Conclusion

Malakoplakia of the testis is one of the benign tumour of granulomatous inflammatory origin, which should be included as one of the differential diagnosis in patients presents with chronic testicular swellings. Those swellings should be treated by orchidectomy to exclude malignancy.

References

- Stanton, M.J. and Maxted, W. (1981) Malakoplakia: A Study of the Literature and Current Concepts of Pathogenesis, Diagnosis and Treatment. Journal of Urology, 125, 139.
- Michaelis, L. and Gutmann, C. (1902) Ubre Einschlusse in Blasentumore. Klin Med, 47, 208.
- Von Hansemann, D. (1903) Ubermalakoplakia der Harnblase. Virchows Archiv Pathol Anat, 173, 302-308.
- 4. 4.plaquin F, schck E, parent C.malkoplakia of testis:urology,21,194.
- Haukohl, R.S. and Chinchinian, H.(1958) Malakoplakia of Testicle-Report of a Case. American Journal of Clinical Pathology, 29, 473-478.
- Alvarez, Bandres, S., Guarch, Troyas, R.M., Cebrian, Lostal, J.L., Ripa, Saldias, L., de Pablo, Cardenas, A., Jimenez,Parra, J.D. (2009) Malakoplakia of Testis: A New Case Report and a Literature Review. Urologic Surgical Pathology,33, 1028-1031.
- McClure, J. (1980) Malakoplakia of the Testis and Its Relationship to Granulomatous Orchitis. Journal of Clinical Pathology, 33, 670-678.
- Ramani p, krishnaswami H, Testicular malakoplakia: scng j. urol, Nephrol., 27, 557.