http://jmscr.igmpublication.org/home/ ISSN (e)-2347-176x ISSN (p) 2455-0450

crossref DOI: https://dx.doi.org/10.18535/jmscr/v11i3.08



# Assessment of the Outcome of USG Guided Percutaneous Drainage of Liver Abscess with and Without Administration of Intra Cavitary Meropenem & Urokinase

Authors

# Dr Jansi.S, Dr K. Gopinathan, Dr J. Devimeenal

Department of Radiology, Government Kilpauk Medical College and Hospital, Chennai, Tamil Nadu – 600010 \*Correspondence Author

#### Dr Jansi.S

#### **Abstract**

**Background:** To evaluate the outcome of USG guided pigtail drainage of liver abscess with administration of intra cavitary meropenem and urokinase. Urokinase by its fibrinolytic action and meropenem with its time dependent local action enhances drainage of liver abscess.

#### **Materials and Methods**

- Pig tail (9 Fr/10Fr) inserted under USG guidance for all patients with liver abscess > 5 cm, pus to be drained from the liver abscess and sent for culture sensitivity.
- Instillation of intracavitary urokinase depends on the size of the abscess (2500 IU / cm of abscess diameter) on the 1<sup>st</sup> day, repeated at 8-hr intervals. Pigtail was clamped for 15 minutes and then unclamped.
- On third day if the organisms in the pus shows culture sensitivity positive for meropenem, 500 mg of meropenem administered inside the abscess, repeated two more times after one and two weeks since the first administration.

**Results:** The outcome of study is assessed by percentage of decrease in size of liver abscess at day 3,5,7,10 and 15 and the duration of hospital stay. It was found that using analysis of variance, p value is 0.032,chi square value 27.979 statistically significant difference exists.

**Conclusion:** Patients treated with intra cavitary drugs meropenem and urokinase had shorter hospital stay (Day 7 (min)-Day 15(max). Control patients had longer hospital stay (>15 days). Combination of urokinase with meropenem shortens the hospital stay

**Keywords**: Liver Abscess, Meropenem & Urokinase.

#### Introduction

Liver abscess requires appropriate diagnosis and early interventions, as they pose an important clinical problem. They are of two types – protozoal / amoebic and pyogenic liver abscess. Causative agent for amoebic abscess is Entamoeba histolytica, usually secondary to intestinal infection<sup>[1]</sup>. Entamoebadispar, entamoeba moshkovskii, entamoeba bangladeshi

are the non pathogenic species closely related to the disease.

Hepatic diverticulum<sup>[2]</sup> is the out pouching from the ventral foregut epithelium. Liver and intrahepatic biliary tree arises from anterior portion of the diverticulum. Based on Bismuth liver segments are defined based on their relationship with portal and hepatic veins<sup>[4]</sup>. For the liver abscess measuring >5cm, percutaneous

pigtail drainage is the treatment of choice, along with systemic antibiotics.

For the liver abscess measuring <5cm ,percutaneous needle aspiration is performed along with systemic antibiotics.

Fibrinolytic drugs like urokinase when administered inside the abscess cavity ,it reduces the viscosity of pus, there by enhances drainage.

Antibiotics like meropenem by time dependent local action causes speedy recovery. 2.3 cases per 100,000 people is the annual incidence rate<sup>[5]</sup>

**Risk factors include**<sup>[6]</sup> Diabetes, Liver cirrhosis, Hepatobiliary or pancreatic disease, etc

**USG** - Hypoechoic mass (arrowheads) with internal echoes produced by echogenic septa (arrow) and debris. Note the absence of internal Doppler signal. Confirmed case of a multimicrobial abscess double target sign<sup>[9]</sup>.

#### **Fungal abscess**

In immunocompromised patients presents in the form of microabscesses.<sup>[10]</sup>

#### **Hydatid Cysts**

. Liver is the most common site to be affected. Next common site is lungs. Causative organisms is the larval stage echinococcus granulosus tapeworm.<sup>[11]</sup>

For liver abscess more than 5 cm, percutaneous drainage is the preferred method. [12]

Only in case of peritonitis, abscess rupture, open surgical approach is preferred. [13]

# Percutaneous needle aspirations<sup>(13)</sup>

For aspiration of pus, spinal needle of 18G is used. Under USG guidance, 5% lignocaine as local anaesthetic, the preferred site is infiltrated. With USG guidance abscess cavity is approached with spinal needle. Correct position is confirmed by pus aspiration. (14) Pus aspirated multiple times with needle in place till no further pus could be aspirated.

After that USG abdomen is performed to look for the residual size of the abscess cavity.

### Percutaneous drainage

(15) Using 10/12 Fr pigtail with modified seldinger technique, largest abscess locule is cannulated, pus aspirated to find the needle position.

The shortest length between the abscess with capsule of liver should be mentioned..

According to Liao et al the following are the predisposing factors for PCD failure - lack of cystic areas, presence of gas, size of abscess >7.3 cm, shortest distance between capsule of liver and the lesion (<0.25 cm)<sup>(16)</sup>.

#### Urokinase

It is a known fact that percutaneous drainage for multilocular abscess has got lower success rates. Many studies show that in empyema/loculated hemothorax,the drainage is enhanced by the injection of fibrinolytics into the pleural cavity. Urokinase causes increase in fibrin turn over, which is not associated with complications like bleeding/ altered coagulation factors. Also urokinase helps in liquefying thick pus and breaks the loculations there by enhances drainage. [17]The dose of urokinase is assigned based on the size of the abscess 3-5cm (25,000 IU),5-10 cm(50,000 IU), >10cm (1,00,000 IU). [18]Among fibrinolytics urokinase is the preferred drug. It is because of:

- ❖ No side effects/systemic effects
- ❖ It is a hydrolase enzyme, High level of fibrin is present in the pus. Within the pus urokinase retains the enzymatic properties, fibrin is split into smaller fragments. Urokinase splits the plasminogen to the active protease like plasmin .It degrades the fibrin. [19]

### Meropenem

In large abscesses, there is poor penetration of systemic antibiotics into the abscess cavity. Volume of the abscess cavity is reduced by the percutaneous drainage, followed by administration of antibiotic into the abscess cavity. So the antimicrobial attains high concentration within the cavity. Half life of these drugs are increased by the proteins in the abscess fluid. Lack of vascularity also promotes the action of the drug<sup>[20]</sup>

The efficacy of the antibiotic depends on the sensitivity of the bacteria to the antibiotic, acidic / anerobic conditions, half life of the drug. To achieve intra cavitary concentration above the minimal inhibitory concentration 500 mg of meropenem has to be instilled.

For time dependent antibiotics, half life of the drug is important, the antibiotic metabolism is by hepatocytes and depends on the protein binding capacity.

In closely spaced abscess, instillation of meropenem in one cavity, may diffuse through the inter abscess membrane into the second cavity. High concentration of meropenem is noted in the tissue surrounding the abscess because of the low protein binding capacity<sup>[20]</sup>

#### **Materials and Methods**

**Study Methodology** 

Study Design: Randomised Control Study

Study Period: From August 2018 – May 2019,

for a period of 10 months

**Study Population:** Patients of both sexes attending the outpatient department and those admitted in the wards in Govt Royapettah Hospital and Government Kilpauk Medical College and Hospital, Chennai.

#### **Inclusion Criteria**

- ❖ All Liver abscess Patients > 5 cm for urokinase instillation
- ❖ Patients with meropenem sensitive liver abscess >5 cm for meropenem instillation
- ❖ Both male and female sexes included

#### **Exclusion Criteria**

- Liver abscess with Culture sensitivity negative for meropenem is excluded for instillation ofmeropenem.
- Coagulation impairment
- Hypersensitivity to meropenem / urokinase
- ❖ Refusal to take part in the study

#### **Data Collection**

Data collection was performed in the included study group using a standard questionnaire/proforma

### Methodology

- ❖ All patients presenting with liver abscess >5 cm
- Pigtail catheter (9Fr/10Fr)
- Urokinase used as abscess-cavity irrigant.
- \* Meropenem.
- ❖ After explaining the details of the procedure, informed consent will be obtained from the patient. Under strict aseptic precaution, under local anaesthesia skin incised using 11size blade. pig tail (9Fr/10Fr) inserted under USG guidance for all patients with liver abscess > 5 cm , pus to be drained from the liver abscess and sent for culture sensitivity. Pig tail catheter is fixed to the skin by 3-0 silk.
- ❖ Instillation of intracavitary urokinase to be done on the first day for all patients with liver abscess > 5 cm. Dose depends on the size of the abscess (2500 IU / cm of abscess diameter) Urokinase dissolved in 10 ml of normal saline was instilled and pigtail is clamped for 30 minutes so that gravity drainage could occur. Patient is followed up by USG.
- ❖ On third day if the organisms in the pus shows culture sensitivity positive for meropenem, 500 mg of meropenem followed by 10 ml of normal saline administered inside the abscess . Patient is followed up by USG.

#### Case - 1

A 48 year old diabetic patient with complaints of right hypochondrial pain ,USG showed well defined heteroechoic collection in right lobe segments.

On day 1 abscess size is 7cm, after draining pus urokinase given.

Day 3 size of the abscess is 6cm. pus culture showed sensitivity to meropenem, but intra cavitary meropenem not given to the patient, the routine systemic antibiotics given to the patient. Day 15 the size is 3 cm. Pigtail is removed on 15<sup>th</sup> day.

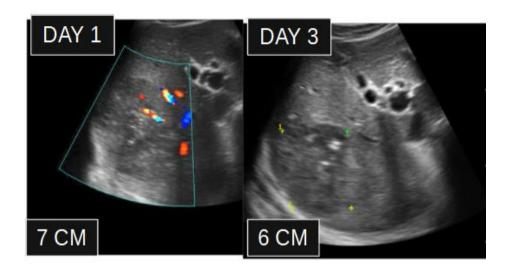

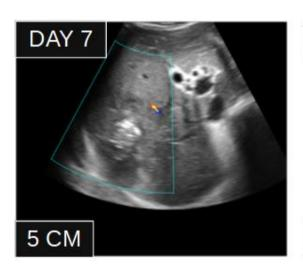

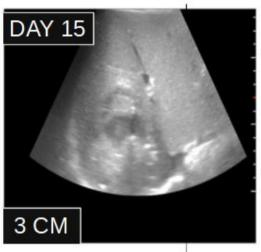

Case - 2
A 65 year old male patient with continuous fever for 10 days, USG showed hypoechoic collection, pigtail inserted, On day 1 abscess size is 9cm, after draining pus, urokinase given. On day 3,pus

culture showed sensitivity to meropenem, so intra cavitary meropenem given to the patient. Day 7 complete collapse of abscess cavity. Patient discharged.

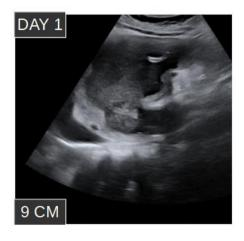

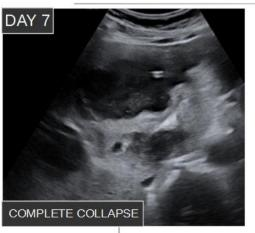

#### Case - 3

A 40 year old diabetic patient with c/o right hypochondrial pain and fever, USG showed well defined heteroechoic collection in right lobe.

On day 1 the size is 7 cm .pigtail inserted. No intracavitary drugs given. But the patient will be routinely getting systemic antibiotics from ward.

On day 3, the size is 6 cm. pus culture sensitivity positive for meropenem. But no intra cavitary meropenem given. Day 7 the size is still 6cm. Day 15 the size is 5cm. the patient got discharged at 18 th day as the size turned 3cm on day 18.

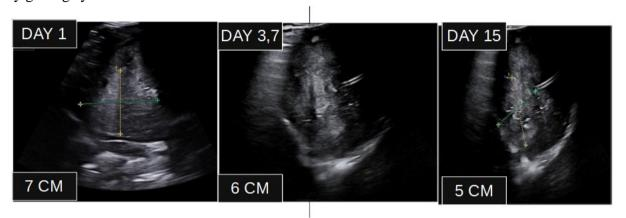

### **Statistical Analysis & Results**

The Data was entered in a excel worksheet and double checked.IBM SPSS version 22 software is used for statistical analysis.

Difference in size of liver abscesses between cases and controls are not statistically significant with chi square value of 0.137 and P value of 0.069. Hence different size of abscesses between cases and controls does not provide selection bias.

### Comparison of Duration of Hospital Stay between Cases and Controls

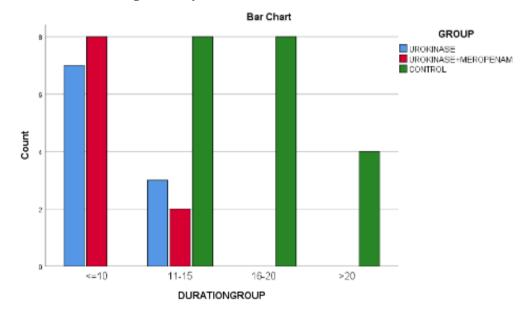

From the above bar chart, we infer that usage of urokinase and combination of urokinase with meropenem shortens the hospital stay, patients treated with these intra cavitary drugs had shorter hospital stay (<15 days). Control patients had longer hospital stay (>15 days).

With chi square value 27.979 and p value <0.05, these values in the table are statistically significant. Usage of intra cavitary urokinase and meropenem significantly decreases duration of hospital stay.

On day 3,7,10,15, the percentage of decrease in size of the liver abscess is significantly greater for the group taking urokinase and meropenem than

the other two. So combined drugs promote easy drainage of liver abscess.

# Analysis of the date of Pigtail Removal (Duration of Hospital Stay in Days Means Plots

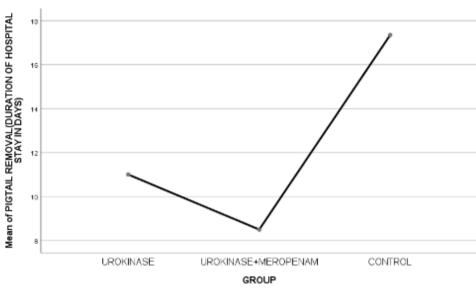

The mean date of pigtail removal for the combined urokinase and meropenem group is (8.50 days) which is elevated than for urokinase alone (12.26 days) and control group (17.35 days). By using analysis of variance, P value < 0.05, the combination of urokinase and meropenem causes statistically significant difference in pigtail removal, causing speedy recovery compared with other two, urokinase statistically differs compared with control.

#### **Discussion**

Distribution of age, lobe, size and co morbidities like pancreatitis, cholelithiasis, etc. among cases and controls are not showing statistically significant difference between cases and controls. Hence eliminates bias.

In our study the percentage of decrease in size of the liver abscess is significantly greater for the group taking urokinase and meropenem than the other twoon day 3,7,10,15,

Percentage of decrease in size of abscess is significantly greater for urokinase group compared to the control group. So combined drugs promote easy drainage of liver abscess.

By using analysis of variance, P value <0.05, the combination of urokinase and meropenem causes statistically significant difference in pigtail removal, causing speedy recovery compared with other two. Urokinase group statistically differs from control group.

So, we infer that usage of urokinase and combination of urokinase with meropenem shortens the hospital stay, (<15 days). Control patients had longer hospital stay (>15 days).

With chi square value 27.979 and p value <0.05, these values in the table are statistically significant. Usage of intra cavitary urokinase and meropenem significantly decreases duration of hospital stay.

In a study **volgelzang et al**<sup>(21)</sup> proved the effect of intra cavitary fibrinolytics in post op intra abdominal hematomas. All the loculations and fibrinous adhesions may delay the complete drainage.

**Lahora et al**<sup>(22)</sup> proved the safety of urokinase, he stated that the drug causes increase in fibrin turnover, which is not associated with complications like bleeding/ altered coagulation factors.

**Park et al**<sup>(23)</sup>showed that urokinase acts by reducing the viscosity of purulent material and there by enhance the flow through the catheter.

According to the study of **Bouros et al**<sup>(24)</sup> the intra pleural instillation of urokinase (50,000 U in 100 ml of 0.9% saline solution) significantly increased the drainage of loculated pleural effusion and parapneumonic effusion.

Urokinase also helps in drainage of multilocular liver abscess, but the success rate is less when compared to the simple abscess without loculations (25,26)

The safety of the drug urokinase in liver abscess is proved in the studies by oh jh, Yoon y<sup>(27)</sup>.

Further studies by Lee KS proved the safety of urokinase in empyema<sup>(28)</sup>

Urokinase in loculated pleural effusions enhances drainage (29)

Few studies show that intra cavitary antibiotics in brain abscess reduced the duration of systemic antibiotics. (30)

Similar concept is used in our study, intra cavitary administration of meropenem reduced the hospital stay.

### Conclusion

Image guided percutaneous drainage of liver abscess has replaced open surgical drainage. Addition of Urokinase on the same day of pigtail insertion and meropenem on third day enhances drainage of liver abscess.

With the follow up of patients with ultrasound on day 3,7,10,15, it was found that image guided percutaneous drainage of liver abscess with combination of intra cavitary urokinase with meropenem shortens the hospital stay

### **Bibliography**

 Julien Santi-Rocca, Marie-Christine Rigothier, Nancy Guillén Host-Microbe Interactions and Defense Mechanisms in the Development of Amoebic Liver Abscesses CLINICAL Microbiology Reviews, Jan. 2009, p. 65–75

- 2. Karim Si-Tayeb,1 Fre´ de´ ric P. Lemaigre,2 and Stephen A. Duncan1 Organogenesis and Development of the Liver DOI 10.1016/j.devcel.2010.01.011
- 3. Victoria Chernyak Montefiore Medical Center Kathryn J. Fowler UC San Diego Claude B. Sirlin UC San Diego Liver Anatomy LI-RADS® v2018 CT/MRI Manual
- 4. Yoshihiro Sakamoto,a Norihiro Kokudo, a,\* Yoshikuni Kawaguchi, a and Keiichi Akitab Clinical Anatomy of the Liver: Review of the 19th Meeting of the Japanese Research Society of Clinical Anatomy Liver Cancer. 2017 Feb; 6(2): 146–160.
- 5. Hossein Akhondi1; Durr E. Sabih2. Liver AbscessTreasure Island (FL): StatPearls Publishing; 2019
- Matthew Chadwick , 1 Leonid Shamban ,
   2 and Michael Neumann2 Pyogenic Liver
   Abscess with No Predisposing Risk
   Factors hindawi .Received 3 July 2018;
   Accepted 19 August 2018; Published 4
   September 2018 risk factors
- Barbara Alkofer, 1 ,\* Corentin Dufay, 1
  Jean Jacques Parienti, 2 Vincent Lepennec,
  3 Sylvie Dargere, 4 and Laurence Chiche
  Are Pyogenic Liver Abscesses Still a
  Surgical Concern? A Western Experience
  HPB Surg. 2012; 2012: 316013
- 8. Sudhir R. Jayakar\*, Prabhat B. Nichkaode Liver abscess, management strategies, and outcome Jayakar SR et al. IntSurg J. 2018 Sep;5(9):3093-310
- RJ Mendez, ML Schiebler, EK Outwater, HY KresselHepatic abscesses: MR imaging findings.- Radiology, 1994 pubs.rsna.org
- 10. Pablo Bächler, MD María José Baladron, MD Christine Menias, MD Ignacio Beddings, MD Ron Loch, MD Eugenio Zalaquett, MD Matías Vargas, MD Sarah Connolly, MD Sanjeev Bhalla, MD Álvaro Huete, MD Multimodality Imaging of

- Liver Infections: Differential Diagnosis and Potential PitfallsRadioGraphics 2016; 36:1001–1023
- 11. Iván Pedrosa, Antonio Saíz, Juan Arrazola, Joaquín Ferreirós, César S. Pedrosa Hydatid Disease: Radiologic and Pathologic Features and Complications may 1 2000 https://doi.org/10.1148/radiographics.20.3. g00ma06795
- 12. Soon CheolBaek 1, Jisun Lee 1, \*, Min Ho Kang 1, \*, Kyung Sik Yi 1, Yook Kim 1, Bum Sang Cho 1, 2, Kil sun Park 1, 2, Sang-Yong Eom 3 Features of Hepatic Abscesses on Computed Tomography: Predicting the Outcomes of Percutaneous Catheter Drainage or Needle Aspiration Iran J Radiol. 2017; 14(1):e13490
- 13. Arshad Khan, Vijay Kumar Tekam\* Liver abscess drainage by needle aspiration versus pigtail catheter: a prospective study International Surgery Journal Khan A et al. IntSurg J. 2018 Jan;5(1):62-68
- 14. Yu-Long Cai, Xian-ZeXiong, Jiong Lu, Yao Cheng, Chen Yang, Yi-Xin Lin, Jie Zhang, and Nan-Sheng Cheng Percutaneous needle aspiration versus catheter drainage in the management of liver abscess: a systematic review and meta-analysis HPB (Oxford). 2015 Mar; 17(3): 195–201.
- 15. Eastiak MF1, Saifullah M, Islam MS, Hossain MJ, Mannan M, Mousumi MS, Alam F, Sultana I, Debnath BC. Pigtail Catheter in the Management of Liver Abscess.Mymensingh Med J. 2015 Oct;24(4):770-5
- 16. Enver Zerem1 and Amir Hadzic Sonographically Guided Percutaneous Catheter Drainage Versus Needle Aspiration in the Management of Pyogenic AJR 2007; 189:W138-Liver Abscess W142

- 17. Jeong Min Lee, M.D., Mi Suk Lee, M.D., Jin Hee Lee, M.D. 2, Seong Hee Ym, M.D. 2 Chong Soo Kim, M.D. 3, Young Min Han, M.D. 3, Ki ChulChoi, M.D. Intracavitary Urokinase in the Treatment of Multiloculated Liver Abscess: A Case Report J Korean Radi O Soc 1997; 37: 31 7-320
- 18. John R. Haaga Dean Nakamoto Thomas Stellato Ronald D. Novak Morris L. G. SilvermanMandell Gavant Stuart Bellmore Intracavitary Urokinase for Enhancement of Percutaneous Abscess Drainage: Phase II Trial AJR2000:174:1681-1685 0361 -803X/00/1746-1681
- 19. Miguelena Bobadilla JM1, de Gregorio Ariza MA, Medrano Peña J. Utility of urokinase in percutaneous drainage treatment of intra-abdominal abscesses 2009 Med Clin (Barc). Nov 7;133(17):662-4. doi: 10.1016/j.medcli.2009.05.018. Epub 2009 Jul 8.
- 20. Gerardo Alvarez-Uria,1 Raghavakalyan Pakam,2 Manoranjan Midde,3 and Praveen Kumar Naik4 Intra-Abscess Administration of Antibiotics Through Ultrasound–Guided Percutaneous Catheter for the Treatment of Pyogenic Liver Abscess J ClinDiagn Res. 2013 Aug; 7(8): 1698–1699.
- 21. Volgelzang RL, Tobin RS, Burstein S, Anschuetz SL, Marzan M, Kozlowski M. Transcatheterintracavitary fibrinolysis of infected extravascular hematoma. AJR 1987; 148: 378-380
- 22. Lohora JM, Haaga JR, Stellato T, Flanigan T, Graham R. Safety of intracavitary urokinase with percutaneous abscess drainage. AJR 1993; 160: 171-174
- 23. Park JK. Kraus FC, Haaga JR. Fluid flow during percutaneous drainage procedures: an in vitro study of the effects of fluid

- viscosity, catheter size, and adjunctive urokinase. AJR 1993: 160: 165-169
- 24. Bouros D1, Schiza S, Tzanakis N. Chalkiadakis **Drositis** G. J, Intrapleuralurokinase versus normal saline in the treatment of complicated parapneumonic effusions and empyema. A randomized, double-blind study.Am J RespirCrit Care Med. 1999 Jan;159(1):37-42.
- 25. Gerzof SG, Johnson WC, Robbins AH, Nabseth DC. Expanded cirteria for percutaneous abscess drainage. Arch Surg 1985; 120 227-232 2.
- 26. Johnson RD, Mueller PR, Ferrucci JT Jr, et al. Percutaneous drainage of pyogenic liver absess. AJR 1985; 144: 463-467
- 27. Oh JH, Yoon Y. Case repoπ of treatment of multiloculated liver abscess 'administration of urokinase through drainage catheter Journal of the Korean Radiological Society 1995; 32: 479-481
- 28. Lee KS, 1m JG, Kim YH, Hwang SH, Bae WK, Lee BH. Treatment of thoracic multiloculatedempyemas with intracavitaryurokinase: a prosepctive study. Radiology 1991; 179: 771-775
- 29. Moulton JS, Moore PT, Mencini RA. Treatment of loculated pleural effusions with transcatheter intracavitary urokinase AJR 1989; 153: 941-945
- 30. Yu X1, Liu R, Wang Y, Zhao H, Chen J, Zhang J, Hu CMedicine (Baltimore). 2017 May;96(21):e6359 May stereotactic intracavity administration of antibiotics shorten the course of systemic antibiotic therapy for brain abscesses?